

Emergency application of extracorporeal membrane oxygenation in a pediatric case of sudden airway collapse due to anterior mediastinal mass: A case report and review of literature

  Muhterem Duyu, M.D.,¹   Zeynep Karakaya, M.D.²

¹Department of Pediatrics, Division of Pediatric Intensive Care Unit, İstanbul Medeniyet University, Prof. Dr. Süleyman Yalçın City Hospital, İstanbul-Türkiye

²Department of Pediatrics, Altınova State Hospital, Yalova-Türkiye

ABSTRACT

Mediastinal masses can compress the respiratory or cardiovascular system, especially when anteriorly located. Obtaining histological material for diagnosis poses a challenge due to the major risk of cardiorespiratory collapse following anesthetic procedure. Our case shows the utility of rescue with venovenous extracorporeal membrane oxygenation (VV-ECMO) after occurrence of such an event and demonstrates the feasibility of administering chemotherapy during VV-ECMO. A 4-year-old boy was referred to the pediatric oncology clinic of our hospital after a large mediastinal mass was observed on chest radiography ordered due to persistent cough. Computed tomography of the thorax revealed a 100×85 mm mass in the anterior mediastinum, surrounding the heart, and showed that there was compression to the trachea, bronchiole, and vascular structures. Percutaneous needle biopsy accompanied by ultrasonography was planned for diagnostic purposes. Low-dose ketamine and midazolam were administered for procedural sedation in the operating room. After the biopsy procedure, the patient developed sudden airway obstruction requiring intubation. Despite 100% oxygen support with a mechanical ventilator, pulse oximeter saturation remained below 80%. Chest X-ray revealed total collapse of the left lung, and the patient's oxygen saturation did not increase with selective left bronchial intubation. Bi-caval dual-lumen ECMO cannula was placed in the internal jugular vein and VV-ECMO was initiated, resulting in swift improvement in hypoxemia. The patient's anterior mediastinal mass shrank rapidly and left lung improved with chemotherapy. The patient remained on ECMO for a total of 9 days and was extubated 2 days after ECMO termination, followed by discharge to the pediatric oncology ward on the 20th day of pediatric intensive care unit stay. It is well known that large, anteriorly-located mediastinal masses carry a considerable risk of causing cardio-pulmonary collapse during procedures involving anesthesia. All life-saving options, including emergency ECMO, should be available before any planned invasive procedures in these patients.

Keywords: Chemotherapy; extracorporeal membrane oxygenation; mediastinal mass; non-hodgkin lymphoma, pediatric intensive care.

INTRODUCTION

Many pediatric malignancies may present with a mass in the mediastinal area. Certain tumors, especially those located in the anterior mediastinal area such as non-Hodgkin's lymphoma (NHL), can compress the tracheobronchial system, as well as the heart and the large vessels associated with the heart.^[1] It is known that general anesthesia during diagnostic core needle biopsy or definitive resection can lead to acute catastrophic airway collapse, which is very difficult to man-

age. It is known that general anesthesia during diagnostic core needle biopsy or definitive resection can lead to acute catastrophic airway collapse, which is very difficult to man-

Cite this article as: Duyu M, Karakaya Z. Emergency application of extracorporeal membrane oxygenation in a pediatric case of sudden airway collapse due to anterior mediastinal mass: A case report and review of literature. *Ulus Travma Acil Cerrahi Derg* 2022;28:1747-1753.

Address for correspondence: Muhterem Duyu, M.D.

İstanbul Medeniyet Üniversitesi, Prof. Dr. Süleyman Yalçın Şehir Hastanesi, Pediatri Kliniği, İstanbul, Türkiye

Tel: +90 216 - 606 52 00 E-mail: drmuhteremduyu@gmail.com

Ulus Travma Acil Cerrahi Derg 2022;28(12):1747-1753 DOI: 10.14744/tjtes.2021.49383 Submitted: 03.03.2021 Revised: 21.04.2021 Accepted: 06.06.2021

OPEN ACCESS This is an open access article under the CC BY-NC license (<http://creativecommons.org/licenses/by-nc/4.0/>).



age, especially in children.^[2,3] After collapse of the airway, tracheal or selective bronchial intubation or emergent tracheostomy may not be successful. In such cases, application of extracorporeal membrane oxygenation (ECMO) until the compression effect caused by the tumor can be eliminated, may be life-saving.^[4,5] There are numerous reports of ECMO utilization in cardiorespiratory collapse caused by mediastinal mass in adults.^[6,7] However, even if it is suggested that pediatric cases with mediastinal mass have a greater risk of cardiopulmonary complications than adults, the experience pertaining to ECMO support in the management of such complications among children is limited.^[8-11]



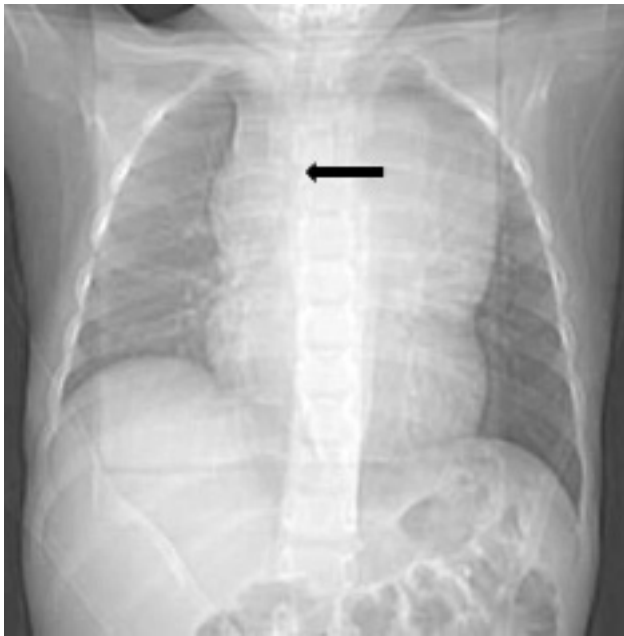

Figure 1. Initial chest radiography shows a wide mediastinum. The lower tracheal was pushed to the right side (black arrow).

We report a case of a pediatric patient with a large anterior mediastinal mass (AMM), later diagnosed as NHL, that resulted in airway collapse during the diagnostic biopsy procedure which was performed with minimal anesthesia after initial attempts with local anesthesia failed. The airway could not be improved through usual approaches and hypoxemia ensued, ultimately resulting in the need for venovenous ECMO (VV-ECMO) support. Informed consent was obtained from the patient's parents for publication.

CASE REPORT

A 4-year-old boy presented with a 10-day history of gradually increasing cough. He was initially diagnosed with pneumonia by his pediatrician and received sefuroxime treatment. Because his symptoms persisted without any improvement, a chest radiograph was obtained and revealed a large mediastinal mass (Fig. 1).

The patient was referred to the pediatric oncology clinic of our hospital with a preliminary diagnosis of malignancy. Computed tomography (CT) of the thorax revealed a 100×85 mm mediastinal mass localized in the superior anterior area that was surrounding the heart and was compressing the right brachiocephalicus truncus, the left common carotid artery, the left subclavian artery, and arcus aorta. Predicted tracheal cross-section area (CSA) measurement was 40% (Fig. 2). Physical examination revealed clear respiratory sounds bilaterally, heart sounds were rhythmic, and there was no cardiac murmur. Venous distension was not present in the neck and there were no intercostal or subcostal retractions. Vital signs showed a body temperature of 36.6°C, pulse oxygen saturation of 96% in room air, respiration rate of 24/min, heart rate of 110/min, and a blood pressure of 92/65 mmHg. Initial laboratory results revealed a white blood cell count of

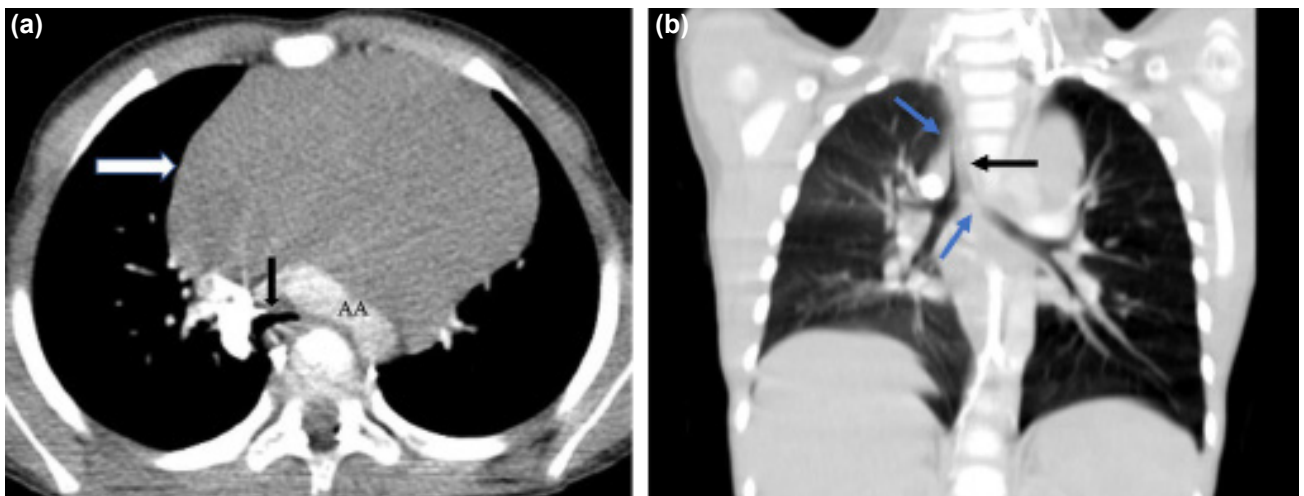

Figure 2. Initial chest computed tomography scan. On image (a), superior anterior mediastinal mass encases pulmonary arteries, trachea, arcus aorta, and bronchus in transverse view. The black arrow indicates the trachea at this point of maximal compression. The predictive cross-sectional area measurement is estimated to be 40%. The white arrow points to the mediastinal mass, which is homogeneous nature. On image (b), mediastinal mass compresses left mainstream bronchus and trachea (blue arrows) and pushes the trachea to the right (black arrow) in coronal view.

$4.44 \times 10^3/\text{mm}^3$ with 49.7% neutrophils, 34.6% lymphocytes, 9.3% monocytes, and 3% atypical lymphocytes, without any leukemic blasts. Venous blood gas examination showed pH: 7.38, PCO_2 : 39 mmHg, PO_2 : 41.2 mmHg, HCO_3^- : 21 mmol/L, and a base deficit of -3.2 mmol/L.

Diagnostic percutaneous core needle biopsy was planned. Although respiratory symptoms of the patient were minimal, the patient was defined to have high risk for the anesthesia procedure due to a predicted CSA measurement of $<50\%$ and accompanying left main bronchus compression. The pediatric intensive care unit (PICU) team was informed about the patient, and the initial decision was to try and undertake the biopsy procedure under local anesthesia. However, the child was uncooperative and all attempts were unsuccessful. With a decision to utilize minimal anesthesia, one dose ketamine and midazolam were given as procedural sedoanalgesia. Accompanied by ultrasonography, tru-cut biopsy was performed by entering through the left lateral thorax wall in the left lateral position. Shortly after the procedure, pulse oxygen saturation dropped below 80% and oxygen saturation did not increase despite bag-mask ventilation and oxygen support; thus, the patient was intubated and transferred to the PICU without delay.

In the PICU, mechanical ventilator support and 100% oxygen still could not improve pulse oxygen saturation above 75%, and the arterial blood gas analysis of the patient revealed pH: 7.37, PCO_2 : 42 mmHg, PO_2 : 44 mmHg, HCO_3^- : 18 mmol/L, and base deficit was -6.4 mmol/L. Chest radiography revealed total collapse in the right lung and hyperaeration in the left lung (Fig. 3). Echocardiography demonstrated normal ventricular function without major external compression in the great arteries. Selective left bronchial intubation was planned using a double-lumen endotracheal tube to ventilate the collapsed lung. However, severe external compression of the left main bronchus, resulting in slit-like opening, distal collapse, and acute angulation away from the carina, prevented the advance-



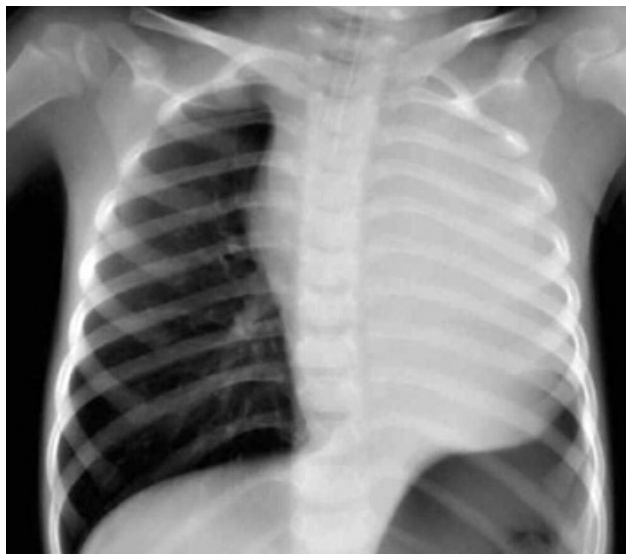

Figure 3. Chest radiography shows total left lung collapse.

ment of the endotracheal tube past the site of compression. The patient was placed in the left lateral recumbent position to reduce mass-related compression on the lung, but there was no change in pulse oxygen saturation. Saturation values ranged between 68% and 73% despite 100% oxygen support, indicating a decreasing trend. On detection of pH: 7.26, PCO_2 : 61 mmHg, PO_2 : 45 mmHg, HCO_3^- : 18 mmol/L, and a base deficit of -7.2 mmol/L in arterial blood gas, we decided to apply VV-ECMO support at the 3rd h of admission to the PICU. A 19 Fr. Avalon Elite Bi-Caval Dual-Lumen ECMO cannula was placed by the pediatric intensivist into the right internal jugular vein of the patient through the Seldinger technique under the guidance of transthoracic echocardiography. The placement and position of the ECMO cannula was confirmed by chest radiography (Fig. 4). The ECMO circuit consisted of a 1.8 m² Maquet polymethylpentene membrane oxygenator with 1/4 inch connector lines, a maquet rota-flow centrifugal pump, and a maquet permanent life support ECMO set (Maquet Cardiovascular, Wayne, NJ, USA). The patient remained hemodynamically stable for the duration of the procedure. After completion of the procedure, ECMO was initiated with 500 revolutions per minute (RPM) and increased by incremental steps of 500 RPM until blood flow rate reached 90 mL/kg/min.

After ECMO application, the pulse oxygen saturation of the patient exceeded 95% with 90% oxygen support. Signs of hypoxemia regressed in blood gas analysis. Lung-protective mechanical ventilation strategy was applied with target saturation values above 82%. To ensure safe ECMO operation, activated clotting time values were maintained between 180 and 220 seconds, and no significant bleeding complications were recorded.

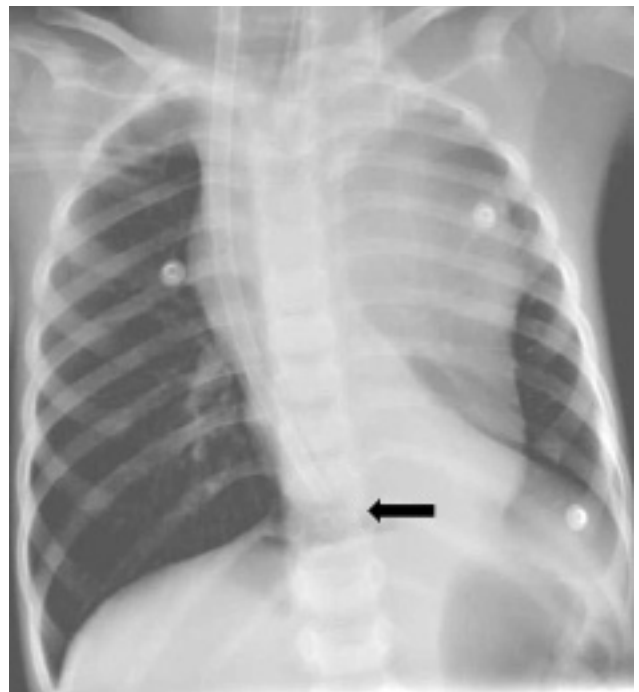

Figure 4. Avalon Elite® is a bicaval dual lumen venovenous ECMO cannula inserted through the right internal jugular vein. The distal end of the cannula is located in the cavoatrial junction (black arrow).



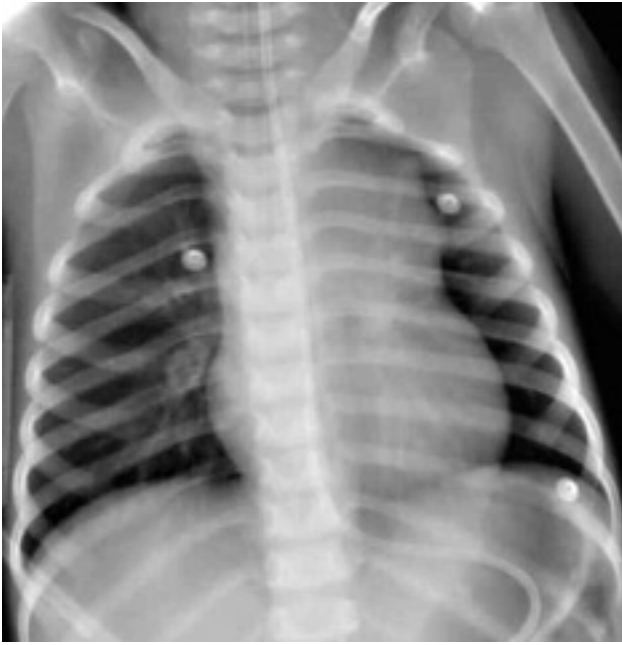

Figure 5. Chest radiography after ECMO decannulation. ECMO: Extracorporeal membraneoxygenation.

Pathological examination of the frozen biopsy tissue was consistent with NHL, ultimately defined as a T-cell lymphoblastic lymphoma. While on VV-ECMO, the patient received intravenous chemotherapy for NHL (CHOP protocol) consisting of high-dose steroids, cyclophosphamide, daunorubicin, and vincristine.^[1] He received standard hyperhydration and alkalization. Lung radiography showed rapid shrinkage of the mediastinal mass in response to chemotherapy induction. The ECMO weaning process was initiated on the 5th day of ECMO. On day 9 of ECMO support, the patient was completely weaned off ECMO and decannulated (Fig. 5). He was extubated 2 days later and discharged to the pediatric oncology ward on the 20th day of PICU stay.

DISCUSSION

Here, we described an effective and life-saving application of VV-ECMO to a pediatric patient with an AMM who developed sudden airway collapse after the use of sedoanalgesic medication for core needle biopsy.

Presentation characteristics of mediastinal mass may vary greatly in all ages, depending on size, location and underlying pathology, and some can be asymptomatic. Around half of adult patients with mediastinal mass are reported to be asymptomatic or present with dyspnea and/or chest pain.^[2] In the pediatric age group, patients may be admitted with non-specific symptoms, such as cough, similar to our patient, and mediastinal mass may be incidentally identified through X-ray ordered for other causes.^[2,3] Infants and small children may be more susceptible than adults to external airway obstruction, because their cartilaginous airways are relatively more compressible. Furthermore, small decreases in airway diameter

create a relatively larger decrease in overall luminal area and can increase airway resistance to a greater degree.^[12]

Mediastinal masses, especially those located anteriorly, are known to have respiratory or cardiovascular risks during anesthesia or diagnostic and/or curative procedures.^[12-14] Patients are typically in the supine position during procedures, thereby increasing the possibility of greater compression from the weight of the mass. With induction of anesthesia, the tone of the respiratory muscles, including the diaphragm and intercostal muscles, are decreased – which compromises functional residual capacity. Subsequently, the transmural pressure decreases and the pleural pressure becomes less negative, thereby increasing the risk for further extrinsic compression during anesthesia.^[5,15] Minimal anesthesia intervention (preferably local anesthesia) and maintenance of spontaneous respiration are suggested in high-risk patients. However, this requires a significant degree of cooperation from the patient, and the chance of converting to general anesthesia is reportedly very high.^[14]

There is a moderate amount of the literature on this topic, but these studies have a number of limitations. The relative rarity of the problem results in there being few pediatric series, even though children may actually be at greater risk than adults for anesthesia-related respiratory complications in such cases.^[8,14] There is a risk for underestimation of the severity of the problem since pulmonary reserves may not be determined accurately, patient history is often insufficient, and there are very few studies emphasizing the importance of the weaker structure of pediatric patients' elastic cartilaginous airways. Due to these risks, researchers have sought to define accurate ways to measure preoperative cardiovascular risk in patients with mediastinal masses using clinical findings together with several diagnostic investigations, such as pulmonary function tests (PFTs), tracheal and bronchial CSA measurements, and mass/chest diameter ratio.^[4,16,17] In addition, the presence of orthopnea and stridor has been identified as key features that were significantly associated with the risk for anesthetic complication in pediatric patients with AMM.^[18,19] However, due to the non-specific nature of the symptoms and the limited ability of the patient to identify symptoms particularly in the younger age group, performing cardiopulmonary risk analysis with only clinical findings may not be sufficient. We also believe it to be important to note that, although our patient did not have severe respiratory symptoms such as dyspnea, orthopnea or stridor, sudden airway collapse still developed during the procedure, indicating that the absence of such features does not guarantee safety.

PFTs, which are used for the assessment of anesthesia-related risks in adults, may not be feasible in children due to the lack of patient cooperation. Thorax CT, on the other hand, may be a more objective modality for risk assessment in both adults and children. Mass/chest ratio, expressed as the diameter of the mass to the diameter of the chest, is one of the measure-

ments that can be obtained from thorax CT. Anesthesia-related complication risk is defined to be low if the ratio is less than 33%; whereas, if the ratio is greater than 45%, the patient is defined to be at high risk. Another measure that can be obtained from CT is the two-dimensional measurement of trachea CSA. The percentage of predicted CSA is obtained by comparing the CSA measured at the narrowest site to the CSA measured in a non-compressed area. It is stated that predicted CSA values of <50% (in other words, presence of a tracheal compression ratio of $\geq 50\%$) increase the risk of life-threatening respiratory complications.^[12,14,15] Our case was initially considered to be have high risk for anesthesia-related complications, because predicted CSA measurement was approximately 40% in thorax CT evaluation and this was accompanied by left main bronchus compression.

Based on the critical nature of mediastinal masses, Hack et al.^[18] proposed pre-operative anesthetic guidelines for high-risk patients; they emphasized that physicians should aim to maintain spontaneous breathing as much as possible, while also avoiding the use of long-acting relaxants to allow a rapid return to spontaneous breathing. It was also noted that changing patient position to alleviate anterior compression would be beneficial. Therefore, it is evident that utilizing local or regional anesthetic techniques is critical to minimize the need for systemic anesthesia in high-risk patients with mediastinal mass.^[14,20] Tanaka et al.^[14] reported safe diagnostic management experiences in pediatric patients with mediastinal tumors with signs of respiratory distress. In their study, diagnostic needle biopsy was applied with local anesthesia, and no complications were reported in five out of the 12 patients. The resection procedure was performed under general anesthesia in one patient and the remaining patients were diagnosed through lower-risk diagnostic procedures, such as peripheral blood smears, flow cytometry, and tumor markers. Another study, by Malik et al.^[21] reported the application of a combinatory approach to prevent complications, including utilization of local anesthetic strategies, placement of patients in the lateral or sitting position during intervention, maintenance of spontaneous breathing, and use of ketamine and minimizing muscle relaxants, in their study of 44 pediatric patients with AMM. They reported no major anesthesia-related complications. However, even if any and all precautions are taken to prevent complications, such events may still occur, as was the case in our patient. In the literature, the risk of anesthesia-related complications in children with AMM has been reported to vary between 5 and 18%, and oxygen desaturation has been identified as the most common complication.^[16,18,19,22]

A needle biopsy was planned under local anesthesia since our patient was in the high-risk group for anesthetic procedure; but attempts were unsuccessful due to inadequate patient cooperation. As a secondary option, low-dose ketamine and midazolam were applied as per the suggestions of the Procedural Sedation (Conscious) and Analgesia Guideline, in-line with the purpose of obtaining biopsy without suppressing

Table 1. Literature review of pediatric patients who underwent ECMO due to mediastinal masses

Author(s) / year of publication	Age (years)	Sex	Underlying diagnoses	The origin of the mass	Reason for ECMO	ECMO type	Duration of ECMO (day)	Survival
1, Frey 9, 2006	10	Male	T-cell non-hodgkin lymphoma	Anterior mediastinal mass	Cardiovascular collapse	VA- ECMO	6	Alive
2, Au 10, 2020	4	Male	Esophageal duplication cyst	Posterior mediastinal mass	Airway collapse	VV-ECMO	2	Alive
3, Huang 8, 2010	15	Female	T-cell acute lymphoblastic leukemia	Anterior mediastinal mass	Cardiovascular collapse	VA-ECMO	2	Dead
4, Wickiser 11, 2006	11	Male	T-cell acute lymphoblastic leukemia	Anterior mediastinal mass	Airway collapse	VA- ECMO	6	Alive
5, Wickiser 11, 2006	4	Male	T-cell non-hodgkin lymphoma	Anterior mediastinal mass	Airway collapse	VA-ECMO	4	Alive
6, Present case	4	Male	T-cell non-hodgkin lymphoma	Anterior mediastinal mass	Airway collapse	VV-ECMO	9	Alive

ECMO: Extracorporeal membrane oxygenation; VA: Veno-arterial; VV: Veno-venous.

spontaneous breathing.^[23] Despite applying minimal sedation and ensuring the continuation of spontaneous breathing, our patient developed life-threatening sudden airway collapse.

There are numerous cases of successful ECMO application in adult patients with acute cardiopulmonary collapse due to AMM-caused compression of extrinsic airways and/or main vessels.^[8,24–26] In the neonatal period, ECMO applications due to mediastinal mass are much less common, and the etiology of applications includes congenital malformations (such as congenital cystic adenomatoid malformations) and, much more rarely, congenital tumors.^[17,27] The experience related to the management of mass-caused acute cardiopulmonary collapse with ECMO application is limited since there are only a small number of cases in the pediatric age group. In fact, a literature review revealed five published cases of pediatric patients, in which ECMO was utilized in the management of complications caused by mediastinal mass. These cases are summarized in Table 1.^[8–11]

Despite the fact that mediastinal masses are recognized as being an indication for ECMO, there are no reports on this issue in the database of the extracorporeal life support organization.^[28] In our patient, emergency VV-ECMO was applied as a life-saving bridge treatment until tumor mass could be reduced via chemotherapy or debulking surgery. The complication leading to the use of ECMO was sudden airway collapse during minimal sedation for a diagnostic procedure, and the need for ECMO became apparent as a result of failure to obtain respiratory improvement with conventional interventions and maneuvers. Chemotherapy induction was preferred instead of debulking surgery to reduce the size of the mass since NHL is typically sensitive to chemotherapy. In-line with expectations, chemotherapy resulted in a swift and significant reduction of mass volume, subsequently leading to the alleviation of compression and the regression of lung collapse. The patient was successfully separated from ECMO after 9 days with treatment, of which the past 4 days included weaning.

This case shows that, even when clinicians are well-aware of the risks and are careful in their preparation, patients with AMM may still suffer from catastrophic anesthesia-related cardiopulmonary complications. In other words, utilizing minimal anesthesia and preserving spontaneous breathing during intervention procedures may not be sufficient to eliminate the risk of sudden airway collapse in cases with high risk for anesthesia-related complications. It should be kept in mind that endotracheal intubation, selective bronchial intubation or other approaches, and maneuvers may fail in such cases, and clinicians should be prepared for the worst-case scenario. We have demonstrated with this case that ECMO is a viable option that will allow maintenance of cardiopulmonary stability and respiratory support while the actual causative pathology – in this case, NHL – can be treated with chemotherapy or debulking. We utilized VV-ECMO over VA-ECMO due to absence of cardiac compromise and to avoid the risks of arterial cannulation.

Conclusion

Children with a large AMM remain as complicated cases that usually cause diagnostic and/or treatment-related challenges. Cardiopulmonary collapse can occur even when the patient receives minimal anesthesia. Compared with adults, pediatric patients appear to be at higher risk for intraoperative respiratory and cardiovascular complications and pose additional challenges to anesthesiologists due to anatomic, physiologic, and age-specific characteristics. We believe that this case underlines the recognized risks for patients with AMMs and demonstrates the utility and feasibility of rescue ECMO as a life-saving procedure that provides the necessary time for respiratory treatment. This report highlights the importance of considering ECMO (when available) for select cases that could be at risk for cardiopulmonary failure secondary to AMM.

Informed Consent: Written informed consent was obtained from the patient parents for the publication of the case report and the accompanying images.

Peer-review: Externally peer-reviewed.

Authorship Contributions: Concept: M.D.; Design: M.D., Z.K.; Supervision: M.D.; Materials: M.D.; Data: M.D., Z.K.; Analysis: M.D., Z.K.; Literature search: M.D., Z.K.; Writing: M.D., Z.K.; Critical revision: M.D.

Conflict of Interest: None declared.

Financial Disclosure: The authors declared that this study has received no financial support.

REFERENCES

1. Linschoten M, Kamphuis JA, Van Rhenen A, Bosman LP, Cramer MJ, Doeveendans PA, et al. Cardiovascular adverse events in patients with non-hodgkin lymphoma treated with first-line cyclophosphamide, doxorubicin, vincristine, and prednisone (CHOP) or CHOP with rituximab (R-CHOP): A systematic review and meta-analysis. *Lancet Haematol* 2020;7:e295–308.
2. Azarow KS, Pearl RH, Zurcher R, Edwards FH, Cohen AJ. Primary mediastinal masses: A comparison of adult and pediatric populations. *J Thorac Cardiovasc Surg* 1993;106:67–72.
3. Lam JCM, Chui CH, Jacobsen AS, Tan AM, Joseph VT. When is a mediastinal mass critical in a child? An analysis of 29 patients. *Pediatr Surg Int* 2004;20:180–4.
4. Blank RS, De Souza DG. Anesthetic management of patients with an anterior mediastinal mass: Continuing professional development. *Can J Anaesth* 2011;58:853–9.
5. Luckhaupt-Koch K. Mediastinal mass syndrome. *Paediatr Anaesth* 2005;15:437–8.
6. Raza HA, Nokes BT, Jaroszewski D, Garrett A, Sista R, Ross J, et al. VV-ECMO for surgical cure of a critical central airway obstruction. *Respir Med Case Rep* 2019;28:100890.
7. Huang YL, Yang MC, Huang CH, Wang CC, Wu ET, Huang SC, et al. Rescue of cardiopulmonary collapse in anterior mediastinal tumor: Case presentation and review of literature. *Pediatr Emerg Care* 2010;26:296–8.
8. Lueck C, Kuehn C, Hoepfer MM, Ganser A, Eder M, Beutel G. Successful use of extracorporeal membrane oxygenation during induction chemotherapy in a patient with mediastinal tumor mass of a T lymphoblastic lymphoma. *Ann Hematol* 2016;95:1719–21.
9. Frey TK, Chopra A, Lin RJ, Levy RJ, Gruber P, Rheingold SR, et al. A

- child with anterior mediastinal mass supported with veno-arterial extracorporeal membrane oxygenation. *Pediatr Crit Care Med* 2006;7:479–81.
10. Au V, Marsh B, Benkwitz C. Resection of a posterior mediastinal mass in a 4-year-old child complicated by difficult airway management and emergent use of extracorporeal membrane oxygenation. *Semin Cardiothorac Vasc Anesth* 2020;24:349–54.
 11. Wickiser JE, Thompson M, Leavey PJ, Quinn CT, Garcia NM, Aquino VM. Extracorporeal membrane oxygenation (ECMO) initiation without intubation in two children with mediastinal malignancy. *Pediatr Blood Cancer* 2007;49:751–4.
 12. Bécharde P, Létourneau L, Lacasse Y, Côté D, Bussi�eres JS. Perioperative cardiorespiratory complications in adults with mediastinal mass. *Anesthesiology* 2004;100:826–34.
 13. Hammer GB. Anaesthetic management for the child with a mediastinal mass. *Paediatr Anaesth* 2004;14:95–7.
 14. Tanaka T, Amano H, Tanaka Y, Takahashi Y, Tajiri T, Tainaka T, et al. Safe diagnostic management of malignant mediastinal tumors in the presence of respiratory distress: A 10-year experience. *BMC Pediatr* 2020;20:292.
 15. Anghelescu DL, Burgoyne LL, Liu T, Li CS, Pui CH, Hudson MM, et al. Clinical and diagnostic imaging findings predict anesthetic complications in children presenting with malignant mediastinal masses. *Paediatr Anaesth* 2007;17:1090–8.
 16. Garey CL, Laituri CA, Valusek PA, St Peter SD, Snyder CL. Management of anterior mediastinal masses in children. *Eur J Pediatr Surg* 2011;21:310–3.
 17. Etches PC, Tiemey AJ, Demianczuk NN. Successful outcome in a case of cystic adenomatoid malformation of the lung complicated by fetal hydrops, using extracorporeal membrane oxygenation. *Fetal Diagn Ther* 1994;9:88–91.
 18. Hack HA, Wright NB, Wynn RF. The anaesthetic management of children with anterior mediastinal masses. *Anaesthesia* 2008;63:837–46.
 19. King DR, Patrick LE, Ginn-Pease ME, McCoy KS, Klopfenstein K, et al. Pulmonary function is compromised in children with mediastinal lymphoma. *J Pediatr Surg* 1997;32:294–9; discussion 299–300.
 20. Turoff RD, Gomez GA, Berjian R, Park JJ, Priore RL, Lawrence DD, et al. Postoperative respiratory complications in patients with Hodgkin's disease: Relationship to the size of the mediastinal tumor. *Eur J Cancer Clin Oncol* 1985;21:1043–6.
 21. Malik R, Mullassery D, Kleine-Brueggeney M, Atra A, Gour A, Sunderland R, et al. Anterior mediastinal masses-A multidisciplinary pathway for safe diagnostic procedures. *J Pediatr Surg* 2019;54:251–4.
 22. Ng A, Bennett J, Bromley P, Davies P, Morland B. Anaesthetic outcome and predictive risk factors in children with mediastinal tumours. *Pediatr Blood Cancer* 2007;48:160–4.
 23. Practice guidelines for moderate procedural sedation and analgesia 2018: A report by the American society of anesthesiologists task force on moderate procedural sedation and analgesia, the American association of oral and maxillofacial surgeons, American college of radiology, American dental association, American society of dentist anesthesiologists, and society of interventional radiology. *Anesthesiology* 2018;128:437–79.
 24. Stewart AS, Smythe WR, Aukburg S, Kaiser LR, Fox KR, Bavaria JE. Severe acute extrinsic airway compression by mediastinal tumor successfully managed with extracorporeal membrane oxygenation. *ASAIO J* 1998;44:219–21.
 25. Wohlfarth P, Ullrich R, Staudinger T, Bojic A, Robak O, Hermann A, et al. Extracorporeal membrane oxygenation in adult patients with hematologic malignancies and severe acute respiratory failure. *Crit Care* 2014;18:R20.
 26. Kim JJ, Moon SW, Kim YH, Choi SY, Jeong SC. Flexible bronchoscopic excision of a tracheal mass under extracorporeal membrane oxygenation. *J Thorac Dis* 2015;7:E54–7.
 27. Seo T, Ando H, Watanabe Y, Harada T, Ito F, Kaneko K, et al. Acute respiratory failure associated with intrathoracic masses in neonates. *J Pediatr Surg* 1999;34:1633–7.
 28. Maratta C, Potera RM, Van Leeuwen G, Moya AC, Raman L, Annich GM. Extracorporeal life support organization (ELSO): 2020 pediatric respiratory ELSO guideline. *ASAIO J* 2020;66:975–9.

OLGU SUNUMU - ��Z

Anterior mediastinal kitleye baėlı ani havayolu kollapsı geli�en pediatrik olguda acil ekstrakorporeyal membran oksijenizasyonu uygulaması: Olgu sunumu ve literat�r�n g�zden ge�irilmesi

Dr. Muhterem Duyu,¹ Dr. Zeynep Karakaya²

¹İstanbul Medeniyet �niversitesi, Prof. Dr. S�leyman Yal�ın �ehir Hastanesi, Pediatri Kliniėi, �ocuk Yoėun Bakım �nitesi, İstanbul

²Altınova Devlet Hastanesi, Pediatri Kliniėi, Yalova

�zellikle anterior yerle�imli olan mediastinal kitleler solunum ya da kardiyovask�ler sisteme bası yapabilir. Anestezi prosed�r�n� takiben kardiy-respiratuvar kollaps riski nedeni ile te�his ama�lı histolojik materyal elde etmek tanıs�l bir zorluk te�kil etmektedir. Olgumuz, bu tarz bir olay sonrasında ven�-ven�z ekstrakorporeyal membran oksijenizasyonu (VV-ECMO) tedavisinin kurtarıcı bir tedavi olarak, kemoterapi s�resince uygulanabilirliėini g�stermektedir. D�rt ya�ında erkek �ocuk, ge�meyen �ks�r�k nedeni ile �ekilen g�ė�s grafisinde b�y�k mediastinal kitle saptanması nedeni ile �ocuk onkoloji kliniėine sevk edildi. G�ė�s bilgisayarlı tomografisinde anterior mediastende 100x85 mm boyutlarında, kalbi saran, trakea, bron� ve damarsal yapıları bası yapan kitle saptandı. Tanıs�l ama�lı olarak ultrasonografi e�liėinde perk�tan iėne biyopsi yapılması planlandı. Operasyon odasında prosed�rel sedasyon amacıyla d��k doz ketamin ve midazolam uygulandı. Biyopsi i�lemi sonrası, ent�basyon gerektiren ani havayolu obstr�ksiyonu geli�ti. Mekanik ventilat�rde %100 oksijen desteėine raėmen, pulse oksimetre sat�rasyonları %80 altında seyretti. G�ė�s grafisinde sol akciėerde total kollaps g�zlendi. Selektif bron�yal ent�basyona raėmen hastanın oksijen sat�rasyonları y�kselmedi. Bi-kaval dual l�menli ECMO kan�l� internal juguler vene yerle�tirildi ve VV-ECMO ba�landı. ECMO sonrası hipoksehide belirgin d�zelme g�zlendi. Kemoterapi ile hastanın �n mediastinal kitlesi hızla k���ld� ve sol akciėer d�zeldi. Hasta ECMO desteėinde dokuz g�n kaldı ve ECMO sonlandırıldıktan iki g�n sonra ekst�be edildi. �ocuk yoėun bakım yatı�ının 20. g�n�nde �ocuk onkoloji kliniėine taburcu edildi. Geni� �n mediastinal kiteli hastaların anestezi prosed�leri sırasında kardiyopulmoner kollaps geli�imi i�in ciddi risk te�kil ettiėi iyi bilinmektedir. ECMO dahil t�m hayat kurtarıcı se�enekler, planlanan invaziv prosed�rlerden �nce hazır olmalıdır.

Anahtar s�z�k�ler: Ekstrakorporeyal membran oksijenizasyonu; kemoterapi; mediastinal kitle; non-hodgkin lenfoma; pediatrik yoėun bakım.

Ulus Travma Acil Cerrahi Derg 2022;28(12):1747-1753 doi: 10.14744/tjtes.2021.49383