

Is it possible to predict appendicitis caused by *Enterobius vermicularis* before surgery?

Abdurrahman Sarmis¹, Hatice Seneldir², Ali Ihsan Anadolulu³

Acute appendicitis (AA) is the most common abdominal surgical emergency worldwide, with an estimated incidence of 233 patients per 100,000 population in a year.^[1] Appendicitis is caused by the inflammation of the appendix, which can be caused by a variety of factors, including infection, blockage, or trauma. If appendicitis is not treated promptly, it can lead to severe complications, such as peritonitis (inflammation of the lining of the abdomen), sepsis (a life-threatening infection), and even death.^[2] Therefore, rapid diagnosis and treatment of AA is essential to avoid the significant morbidity and mortality associated with appendiceal perforation.^[3] Despite advances in diagnostic imaging and clinical scoring systems, the timely diagnosis of AA remains challenging for most practitioners, particularly before the onset of complications.^[4] Appendectomy, performed either through open laparotomy or laparoscopy, is the definitive treatment for AA.^[5]

The nematode parasite *Enterobius vermicularis* (EV), a pinworm, causes enterobiasis (pinworm infestation) in humans. Enterobiasis is common globally, affecting both temperate and tropical climates, with an estimated 1 billion people infected.^[6] Adults are also at risk of enterobiasis, although it mainly

Abstract

Objectives: This study aimed to develop statistical models based on hemogram data to predict the presence of the nematode parasite *Enterobius vermicularis* (EV) in the appendix before surgery.

Patients and methods: The retrospective case-control study was generated from histopathological data of appendectomy 9,605 patients between January 1, 2007, and August 1, 2023. *Enterobius vermicularis* was detected in 32 patients (24 pediatric and 8 adult patients). Six patients were excluded due to missing hemograms, and 26 participants (pediatric patients: 10 males, 9 females; mean age: 11.1±4.4 years; range, 2 to 17 years & adult patients: 1 male, 6 females; mean age: 39.9±14.7 years; range, 22 to 68 years) were evaluated. The control (non-EV) group was composed of 99 randomly selected patients (42 males, 57 females; mean age: 18.3±13.5 years; range, 2 to 68 years) of nonparasitic acute appendicitis with available preoperative hemogram data. Univariate analysis was conducted on hemogram parameters to compare the groups, followed by predictive modeling using binomial logistic regression.

Results: *Enterobius vermicularis* was present in 0.33% of all appendicitis patients and in 0.54% of pediatric patients. Histopathological diagnosis of appendicitis was present in 46.8% of EV patients, with a higher rate among pediatric patients (50%) compared to adult patients (37.5%). Patients with EV exhibited significantly lower counts of neutrophils and white blood cells in comparison to the non-EV group (p-values 0.031 and 0.046, respectively). The most effective EV prediction model (area under the curve: 0.685 [0.528-0.770]) ultimately included platelet distribution width and neutrophil count after evaluating all parameters (with corresponding p-values of 0.022 and 0.042, respectively).

Conclusion: It is difficult to predict the presence of EV based on hemogram data prior to appendectomy. Studies that collect large amounts of data from multiple centers and different populations could provide better predictive models.

Keywords: Acute appendicitis, *Enterobius vermicularis*, hemogram, neutrophil, white blood cell.

Received: October 10, 2023

Accepted: January 15, 2024

Published online: March 27, 2024

Correspondence: Abdurrahman Sarmis, MD.

E-mail: asarmis@gmail.com

¹Department of Medical Microbiology Laboratory, Göztepe Prof. Dr. Süleyman Yalçın City Hospital, Kadıköy, İstanbul, Türkiye

²Department of Medical Pathology, İstanbul Medeniyet University Faculty of Medicine, İstanbul, Türkiye

³Department of Pediatric Surgery, İstanbul Medeniyet University Faculty of Medicine, İstanbul, Türkiye

Citation:

Sarmis A, Seneldir H, Anadolulu Aİ. Is it possible to predict appendicitis caused by *Enterobius vermicularis* before surgery? Turkish J Ped Surg 2024;38(1):13-21. doi: 10.62114/JTAPS.2024.6.

affects the pediatric population. Schoolchildren living in crowded and unsanitary conditions are the most susceptible to infestation.^[7,8] Diagnosis of enterobiasis

is based on clinical presentation or microscopic identification of pinworm eggs due to the lack of specific stool or serological tests.

It is difficult to diagnose enterobiasis at the initial diagnosis of appendicitis due to the emergent nature of the disease. The first six patients of EV detected in the appendix were reported in 1899.^[9] Despite many studies assessing the link between EV and appendicitis, the association has not been clearly established.^[10-14] Therefore, this study aimed to develop statistical models based on laboratory data to predict the presence of the parasite in the appendix before the surgery.

PATIENTS AND METHODS

Data on histopathological examination results for all patients (n=9,605) of appendectomy were obtained from the information system of the Göztepe Prof. Dr. Süleyman Yalçın City Hospital between January 1, 2007, and August 1, 2023. Thirty-two patients (24 pediatric and eight adult patients) with EV detected by histopathological examination were identified. Their hemogram data at the first hospital admission were then collected from the hospital information system. There were six patients without laboratory data due to exchange in software systems during this long period, and these patients were

excluded, yielding 26 participants (pediatric patients: 10 males, 9 females; mean age: 11.1 ± 4.4 years; range, 2 to 17 years & adult patients: 1 male, 6 females; mean age: 39.9 ± 14.7 years; range, 22 to 68 years) for the final analysis, with 19 pediatric and seven adult patients included in the study as the EV group. Ninety-nine randomly selected patients (42 males, 57 females; mean age: 18.3 ± 13.5 years; range, 2 to 68 years) with available laboratory data and no parasite detected by histopathological examination were used as controls (non-EV group). Controls were selected from the non-EV group of approximately the same age and sex as the EV patients at both stages. The flow diagram of the study is illustrated in Figure 1.

After obtaining data from the hospital information system, the previously stained slides with EV detected were retrieved from the archive, and all slides were examined under a microscope for the presence of EV. The slides had been stained with hematoxylin and eosin previously. The presence of the parasite was confirmed before the statistical analysis.

Hemogram parameter values of the patients and the controls were obtained from the hospital information system. White blood cell count (WBC), lymphocyte count, neutrophil count, monocyte count, eosinophil count, platelet count, mean platelet volume, platelet

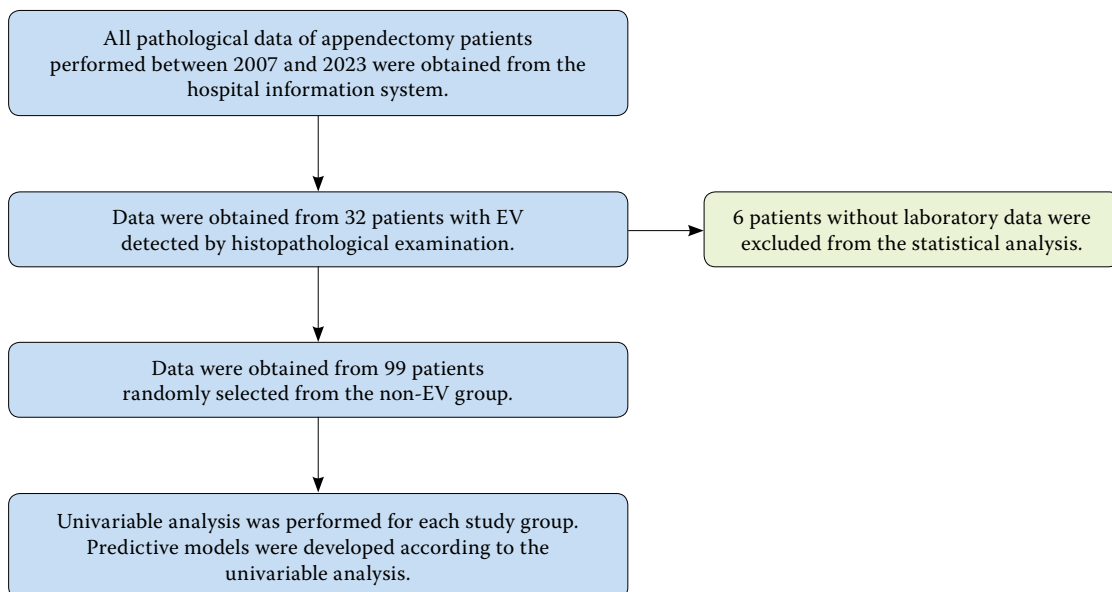

Figure 1. Flowchart of the study.

EV: *Enterobius vermicularis*.

distribution width (PDW) values, two known indexes (systemic inflammatory index [SII] and systemic inflammatory response index [SIRI]), and different formulas generated from these parameters were used for statistical analysis. These formulas were as follows: LxM (lymphocyte count multiplied by monocyte count), LxMxN (lymphocyte multiplied by monocyte count multiplied by neutrophil count), MLR (monocyte to lymphocyte ratio), MxN (monocyte multiplied by neutrophil count), NLR (neutrophil to lymphocyte ratio). The formulas of SII and SIRI were neutrophil $\times$ platelet/lymphocyte count, and neutrophil $\times$ monocyte/lymphocyte count, respectively. C-reactive protein (CRP) was excluded due to incomplete data in some patients.

Statistical analysis

Statistical analyses were performed with Jamovi version 2.4.5 (www.jamovi.org). After obtaining all the data in a Microsoft Excel (Microsoft Corp., Redmond, WA, USA) file, the frequencies of patients EV detected in histopathological examination were determined (descriptive analysis). Then, with the presence of

disease as the dependent variable, the Mann-Whitney U test was used to determine the effect of each parameter, and the significance of the differences was found (univariate analysis). Univariable analyses were performed for each study group in both stages of the study. A p -value <0.05 was considered significant, binomial (bivariate) logistic regression was performed with the parameters significant for their role in disease detection, and the models were tested. Models with the highest area under the curve on the receiver operating characteristic (ROC) curve were identified and their sensitivity and specificity were calculated (predictive analysis). Predictive analysis was based on logistic regression to obtain a probability for each individual to belong to the EV group. The ROC curve was plotted to show the different decision thresholds.

RESULTS

The findings indicated that EV was present in 32 (0.33%) of 9,605 patients of appendicitis and 24 (0.54%) of 4,407 pediatric patients. Figure 2 displays the images of the parasites found in the

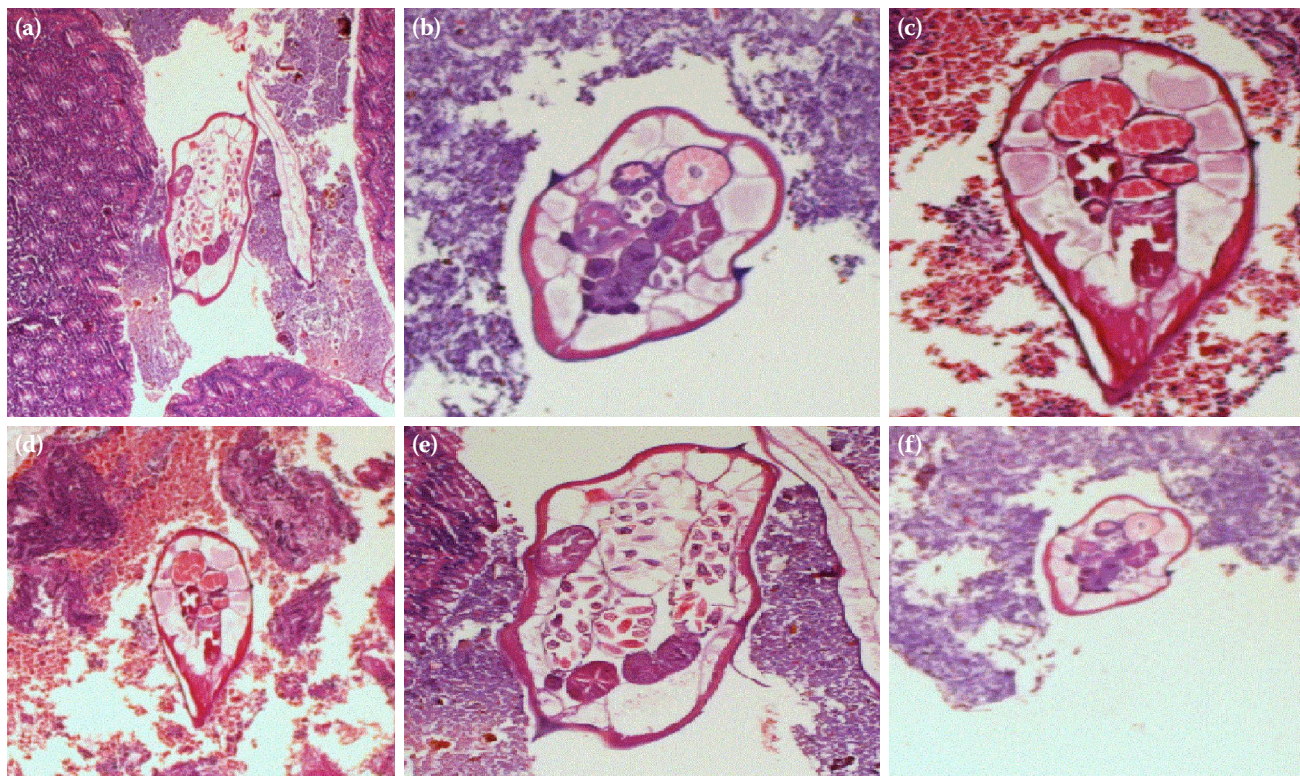

Figure 2. Images of the parasites detected in the histopathological examination of slides stained with hematoxylin and eosin (H&E, (a) $\times 100$, (b) $\times 200$, (c) $\times 200$, (d) $\times 100$, (e) $\times 200$ and (f) $\times 100$ magnification from top left to bottom right).

appendix vermiformis. Table 1 demonstrates the clinicopathological and demographic characteristics of all 32 patients with EV detected in histopathological examination of appendix vermiformis. Clinical diagnosis and laboratory

data are missing for 11 and 6 patients, respectively, due to a change in the hospital information system over the past 10 years. Most of the patients presented to the hospital with abdominal pain and had a diagnosis of acute abdomen' prior to surgery. There

TABLE 1
Clinicopathological and demographic characteristics of patients with EV detected in histopathological examination of appendix vermiformis

Patients no	Age/Sex	Preoperative diagnosis	Postoperative diagnosis	Pathological appendicitis (n/n=15/32)	Lymphoid hyperplasia (n/n=22/32)	White blood cell count	Neutrophil count
1	2/F	Intussusception	Acute app.	No	Yes	14.5	9
2	5/M	Acute abdomen	Bezoar	No	Yes	12.3	7.54
3	6/F	Acute abdomen	Acute app.	No	Yes	19.6	15.5
4	7/M	Acute abdomen	Acute app.	Yes	Yes	15.5	12.19
5	8/F	Acute abdomen	Acute app.	Yes	Yes	14.7	12.3
6	9/M	Acute abdomen	Acute app.	Yes	No	8.6	7.23
7	9/M	Acute abdomen	Acute app.	Yes	Yes	11.1	6.73
8	10/F	Acute abdomen	Acute app.	No	Yes	8.9	7.24
9	11/M	Acute app.	Acute app.	No	Yes	15.4	10.9
10	11/F	Acute abdomen	Acute app.	No	Yes	6.8	3.17
11	11/F	Acute abdomen	Acute app.	No	Yes	13.3	6.66
12	11/M	Acute abdomen	Acute app.	Yes	Yes	10.1	8.27
13	12/F	Missing	Missing	No	Yes	Missing	Missing
14	12/M	Missing	Missing	Yes	No	Missing	Missing
15	12/F	Missing	Missing	No	Yes	Missing	Missing
16	14/F	Missing	Missing	No	Yes	Missing	Missing
17	15/M	Acute abdomen	Acute app.	Yes	Yes	17.06	12.56
18	15/M	Acute abdomen	Acute app.	Yes	Yes	14	12.34
19	15/F	Missing	Missing	Yes	No	12.9	12
20	16/F	Acute abdomen	Acute app.	No	Yes	8.1	6.3
21	16/M	Missing	Missing	Yes	No	8.9	6.19
22	17/M	Acute abdomen	Acute app.	Yes	Yes	14.22	11.32
23	17/F	Missing	Missing	No	Yes	11.2	8.61
24	17/M	Missing	Missing	Yes	No	Missing	Missing
25	18/F	Missing	Missing	Yes	No	Missing	Missing
26	22/M	Acute app.	Acute app.	Yes	Yes	12.7	9.27
27	30/F	Missing	Missing	No	Yes	7.8	4.68
28	35/F	Acute app.	Acute app.	No	No	17	15.5
29	36/F	Acute app.	Acute app.	No	Yes	14.1	8.91
30	41/F	Acute app.	Acute app.	No	No	10.1	6.45
31	47/F	Missing	Missing	Yes	No	13.75	11.21
32	68/F	Over cancer	Cancer+ Acute app.	No	No	7.3	5.15

EV: *Enterobius vermicularis*.

were pathological findings of AA in all of the patients except for two adult patients (Patients 28 and 32). Although Patient 28 was admitted with abdominal pain and had a high WBC, the pathological findings did not support the diagnosis. Patient 32 had major cancer surgery with normal WBC level, indicating that the presence of EV was likely incidental. Fifteen (46.8%) out of 32 patients with EV had a histopathological diagnosis

of appendicitis (12 out of 24 pediatric patients, 50%; three out of eight adult patients, 37.5%).

Significantly lower neutrophil and WBC counts were found in patients with EV compared to the non-EV group. Although some other inflammatory parameters (L×M×N, MLR, M×N, monocyte count, NMR, NLR, SII, and SIRI) were lower in EV patients, the differences were not significant. There were no

TABLE 2
Univariable analysis of all parameters between two groups

Parameters	Non-EV group (n=99)					EV* group (n=26)					p
	n	%	Mean±SD	Median	25 th -75 th percentile	n	%	Mean±SD	Median	25 th -75 th percentile	
Age				14.0	11.0-17.0				15.0	9.25-20.8	0.86
Basophil				0.0400	0.0200-0.0800				0.0200	0.0125-0.0500	0.11
E/M				0.0916	0.0174-0.1990				0.1430	0.0253-0.3480	0.19
E/N				0.00775	0.00110-0.01500				0.01210	0.00326-0.02780	0.19
EO				0.060	0.010-0.155				0.100	0.030-0.217	0.36
HCT				39.0	36.0-41.5				38.0	37.0-41.0	0.97
HGB				13.1	11.9-13.9				12.9	12.3-13.6	0.95
L×M				1.43	0.80-2.42				1.49	0.69-2.34	0.83
L×M×N				15.6	7.91-27.9				13.3	4.91-25.4	0.29
LYM				1.90	1.30-2.70				2.15	1.37-2.90	0.64
MLR				0.408	0.261-0.604				0.355	0.226-0.570	0.28
M×N				8.47	5.21-11.9				7.04	4.09-9.01	0.076
MON				0.770	0.570-1.000				0.690	0.570-0.987	0.52
MPV				8.70	6.70-10.4				8.20	6.50-9.25	0.14
NMR				13.5	10.5-17.3				11.4	9.26-16.6	0.29
NEU				11.1	7.92-13.8				8.76	6.68-11.8	0.031
NLR				5.58	2.86-10.5				4.59	2.30-6.92	0.21
PDW				16.4	16.1-17.1				16.3	15.7-16.8	0.074
PLT				283	226-325				266	218-329	0.94
SII				1551	943-2793				1341	720-2124	0.22
SIRI				4.49	2.41-7.68				3.52	1.68-4.96	0.071
WBC				14.3	10.9-16.9				12.8	9.20-14.4	0.046
MCV			83.3±4.78					83.6±5.94			0.83
Sex											
Female	57	58				15	58				0.99
Male	42	42				11	42				-

EV: *Enterobius vermicularis*; IQR: Interquartile range; E/M: Eosinophil/monocyte count; E/N: Eosinophil/neutrophil count; EO: Eosinophil count; HTC: Hematocrit; HGB: Hemoglobin; L×M: Lymphocyte multiply monocyte count; L×M×N: Lymphocyte multiply Monocyte multiply Neutrophil count; LYM: Lymphocyte count; MLR: Monocyte to lymphocyte ratio; M×N: Monocyte multiply neutrophil count; MON: Monocyte count; MPV: Mean platelet volume; NMR: Neutrophil to monocyte ratio; NEU: Neutrophil count; NLR: Neutrophil to lymphocyte ratio; PDW: Platelet distribution width; PLT: Platelet count; SII: Systemic inflammatory index; SIRI: Systemic inflammatory response index; WBC: White blood cell count; MCV: Mean corpuscular volume.

TABLE 3
Model coefficients to predict EV

Predictor	Estimate*	95% CI		SE**	Z	p	Odds ratio	95% CI	
		Lower	Upper					Lower	Upper
Intercept	10.193	1.274	19.11148	4.5505	2.24	0.025	26708.334	3.575	2.00e+8
PDW	-0.630	-1.171	-0.08944	0.2760	-2.28	0.022	0.532	0.310	0.914
Neutrophil count	-0.118	-0.231	-0.00424	0.0580	-2.03	0.042	0.889	0.793	0.996

EV: *Enterobius vermicularis*; CI: Confidence interval; * Estimates represent the logarithm of the odds ratio between the EV group and the Non-EV group; **: Standard error; PDW: Platelet distribution width.

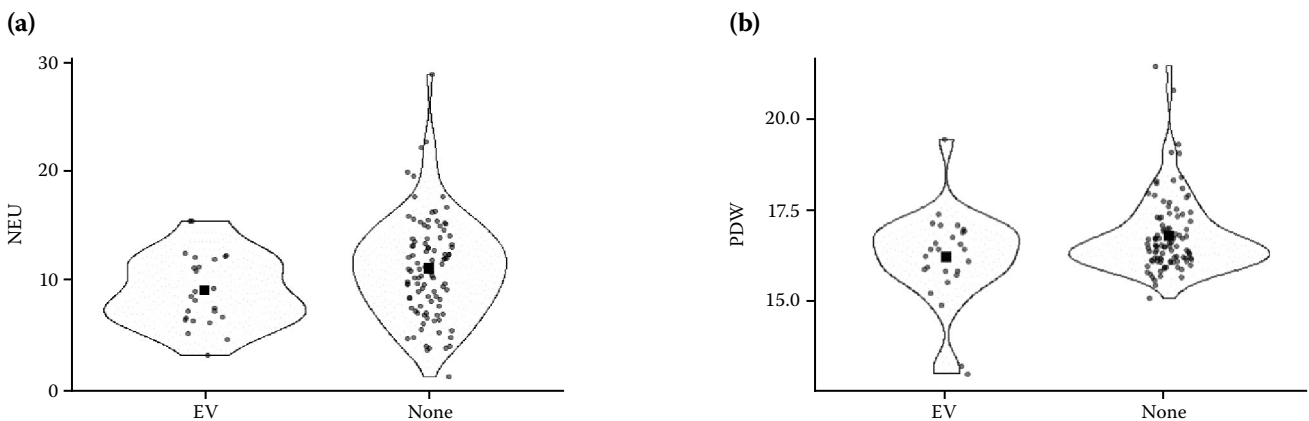

Figure 3. Data distribution of (a) neutrophil (NEU) count and (b) Platelet distribution width (PDW).

EV: *Enterobius vermicularis*.

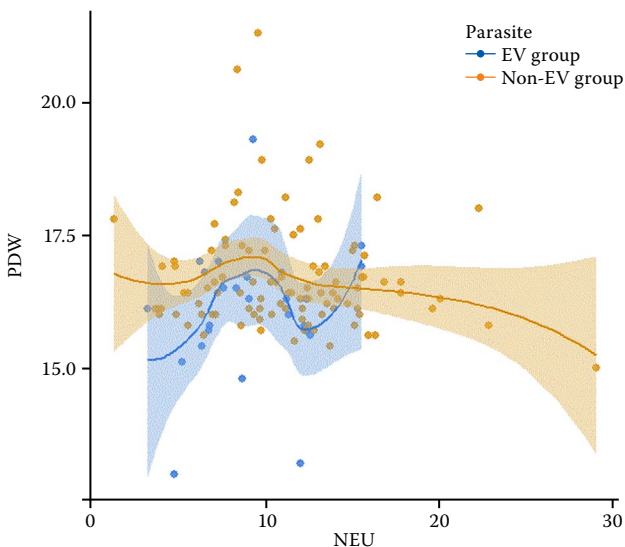

Figure 4. Scatter plot of PDW and neutrophil count with standard deviations.

EV: *Enterobius vermicularis*; NEU: Neutrophil; PDW: Platelet distribution width.

significant differences in demographic parameters (age and sex) between the groups ($p=0.86$ and $p=0.99$, respectively). The number of eosinophils was slightly higher in the EV group, but the difference was not significant ($p=0.36$). Hemoglobin, hematocrit, mean platelet volume, PDW, and platelet levels were also slightly and insignificantly lower in the EV group (Table 2). After obtaining these univariable results, we performed predictive binomial multiple logistic regression analyses with different parameters. Adjusting neutrophils and WBC as a predictive model did not give the best result. Therefore, we also tested other insignificant parameters. The best model eventually included PDW and neutrophil after testing all parameters (p -values in the model were 0.022 and 0.042, respectively). Platelet distribution width had a higher Z-score than neutrophil count (Table 3). Figures 3 and 4 highlight the data distribution and scatter plot of PDW and neutrophil values of the groups, respectively. The ROC curves of PDW, neutrophils, and the best model to identify possible

TABLE 4					
Possible reference cut-off values to detect EV patients for the parameters in the best model					
Parameter	Reference cut-off	Sensitivity%	Specificity%	AUC	95% CI
Neutrophil count	≤ 8.91	68.7	50.0	0.638	0.549-0.724
Neutrophil count	≤ 9.27	65.7	57.7	0.638	0.549-0.724
Neutrophil count	≤ 10.9	51.5	61.5	0.638	0.549-0.724
PDW	≤ 16.3	60.6	46.2	0.614	0.525-0.702
PDW	≤ 16.5	46.5	57.7	0.614	0.525-0.702

EV: *Enterobius vermicularis*; AUC: Area under curve; CI: Confidence interval; PDW: Platelet distribution width.

cut-off values for detecting EV patients were extracted. Table 4 and Figure 5 show the possible cut-off values with the sensitivity and specificity rates and the ROC curve of the best model, respectively.

DISCUSSION

The main finding of this study was the effect of PDW and neutrophil count in predicting the presence of EV in the appendix vermiformis prior to appendectomy. Neutrophil parameters and indices have been investigated in various studies on appendicitis. Zachos et al.^[15] found the best model, including the pediatric appendicitis score, neutrophil percentage, and CRP, to predict the risk of complicated appendicitis in children. Corkum et

al.^[16] found that an absolute neutrophil count over 8,000/mm³ may be an indication that further imaging is required in suspected patients of appendicitis. Therefore, the neutrophil count is significant in diagnosing appendicitis. Nonetheless, the precise function of neutrophils in appendicitis patients associated with EV is currently undefined. In a separate study, researchers compared 420 patients of AA in the non-EV group with 11 patients in the EV group and found no significant difference in neutrophil count and WBC.^[17] However, the non-EV group displayed higher SII levels. The restricted number of EV patients (n=11) poses a significant limitation to this study. Additionally, the EV group exhibited a considerably lower inflammation rate (n=4, 57%) compared to our findings of a more closely aligned inflammation rate (46.8%). One study has concluded that EV does not cause appendicitis.^[14] However, our elevated inflammation rate indicates that EV could potentially lead to appendicitis, although it may also be incidentally detected.

Platelet distribution width is also a key parameter in the best model found in the present study. To our knowledge, PDW has not been studied in appendicitis associated with EV. We found no significant difference in univariable analysis, but PDW had a higher Z-score and lower p-value than another meaningful parameter neutrophil in the best model for predicting EV. The difference in PDW between surgically and medically treated adult AA patients has been studied, and lower PDW values were found in the surgically treated group.^[18] This result seems to contradict our findings due to the lower inflammation in our EV group. However, most of the participants in our study were children (19 pediatric and seven adult patients in the EV group). Another study found no significant difference

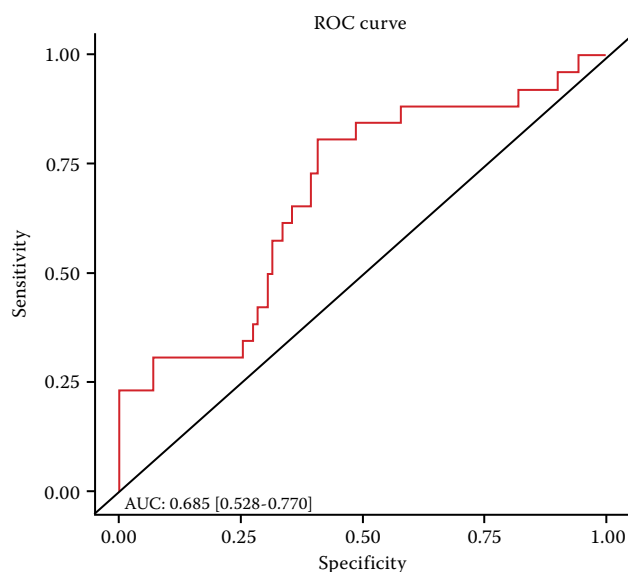

Figure 5. Receiver operating characteristic curve of the best model.

ROC: Receiver operating characteristic; AUC: Area under the curve.

in PDW between perforated and nonperforated appendicitis.^[19] No significant differences between the groups in the present study; however, none of the studies developed a predictive model. Table 4 illustrates feasible reference cut-off values for detecting EV patients using PDW and neutrophil count. A neutrophil count of ≤ 8.91 displayed the greatest sensitivity (68.7%) with an acceptable specificity rate (50%) for a cut-off value. The low number of patients in the investigation could be the reason for this result. More comprehensive data is necessary to achieve better outcomes.

A significantly lower WBC was found in the EV group as compared to the non-EV group in this study, which is supported by several studies. Ozen et al.^[20] found lower WBC, neutrophils, and CRP and higher eosinophils in patients with EV detected in the appendix vermiformis. Akkapulu and Abdullazade^[21] also found lower WBC in the EV-detected group. Appendicitis with EV was shown to have less inflammation and lower SII.^[17,20] Therefore, WBC may also be useful in the preoperative assessment of patients with acute abdomen. In our study, the median and 25th and 75th quartiles of WBC in the EV and non-EV groups were 12.8 (9.20-14.4) and 14.3 (10.9-16.9), respectively. If AA is suspected, a lower-than-usual leukocytosis may give an idea of EV. In such patients, it is important to inquire about symptoms and exposure history to EV infestation and consider performing a cellophane (scotch) tape test to aid in diagnosis and treatment. Anthelmintic therapy should be applied after an accurate diagnosis.

Accurately diagnosing EV infestation still presents significant challenges. While the gastrointestinal system is the primary site of infestation, infestation of the vulva and keratitis have been reported.^[22-25] The main part of the parasite life cycle is in the gastrointestinal system. Therefore, the cellophane tape method is still the most sensitive laboratory test for diagnosis.^[26] However, diagnosis depends on clinical symptoms in addition to the tape method. Most patients are asymptomatic, but perianal pruritus, insomnia, restlessness, and irritability may occur, particularly in children.^[27] This asymptomatic clinical presentation in most patients makes diagnosis difficult. Therefore, new studies are needed to determine a biomarker for EV infestation. In our study, we investigated AA patients with EV detection. However, despite screening

histopathology results of appendectomy material over the last 16 years, we found only 32 patients. Unfortunately, hemogram values were available in only 26 of these patients, which constituted a limitation of this study. Multicenter studies from different populations with more patients would give better results.

In conclusion, as one of the most common parasites in the world, EV can be a rare cause of appendicitis. It is difficult to predict the presence of the parasite before surgery when AA is suspected. However, WBC and neutrophil counts are lower than in the usual appendicitis, and a model composed of PDW and neutrophil count could give an idea about the parasite. The cellophane tape method could be used for early and fast diagnosis in suspected patients. Studies that collect large amounts of data from multiple centers and different populations could provide better predictive models. A model with a higher area under the curve closer to one could serve as a biomarker for EV in AA.

Ethics Committee Approval: The study protocol was approved by the Istanbul Medeniyet University Göztepe Training and Research Hospital Clinical Research Ethics Committee (date: 20.09.2023, no: 2023/0585). The study was conducted in accordance with the principles of the Declaration of Helsinki.

Patient Consent for Publication: A written informed consent was obtained from the parents and/or legal guardians of the patients.

Data Sharing Statement: The data that support the findings of this study are available from the corresponding author upon reasonable request.

Author Contributions: Conceived and designed the study: A.S., H.S.; Collected, analyzed, and interpreted the data: A.S., H.S., A.I.A.; Drafted the manuscript: A.S. The authors contributed to the paper as follows. All authors reviewed and approved the final version.

Conflict of Interest: The authors declared no conflicts of interest with respect to the authorship and/or publication of this article.

Funding: The authors received no financial support for the research and/or authorship of this article.

REFERENCES

1. Guan L, Liu Z, Pan G, Zhang B, Wu Y, Gan T, et al. The global, regional, and national burden of appendicitis in 204 countries and territories, 1990-2019: A systematic analysis from the Global Burden of Disease Study 2019. *BMC Gastroenterol* 2023;23:44. doi: 10.1186/s12876-023-02678-7.

2. Deo KK, Yogi P, Niroula A, Maharjan S. Appendicitis among patients admitted to the department of surgery of a tertiary care centre: A descriptive cross-sectional study. *JNMA J Nepal Med Assoc* 2023;61:10-3. doi: 10.31729/jnma.7980.
3. Aydın Ç, Çelik F. How did the Covid-19 pandemic affected children acute appendicitis? *Turkish J Ped Surg* 2023;37:61-8.
4. Snyder MJ, Guthrie M, Cagle S. Acute appendicitis: Efficient diagnosis and management. *Am Fam Physician* 2018;98:25-33.
5. Jaschinski T, Mosch C, Eikermann M, Neugebauer EA. Laparoscopic versus open appendectomy in patients with suspected appendicitis: A systematic review of meta-analyses of randomised controlled trials. *BMC Gastroenterol* 2015;15:48. doi: 10.1186/s12876-015-0277-3.
6. Laoraksawong P, Pansuwan P, Krongchon S, Pongpanitanont P, Janwan P. Prevalence of Enterobius vermicularis infections and associated risk factors among schoolchildren in Nakhon Si Thammarat, Thailand. *Trop Med Health* 2020;48:83. doi: 10.1186/s41182-020-00270-3.
7. Suraweera OS, Galgamuwa LS, Iddawela D, Wickramasinghe S. Prevalence and associated factors of Enterobius vermicularis infection in children from a poor urban community in Sri Lanka: A cross-sectional study. *Int J Res Med Sci [Internet]* 2017;3:1994-9.
8. Wang S, Yao Z, Hou Y, Wang D, Zhang H, Ma J, et al. Prevalence of Enterobius vermicularis among preschool children in 2003 and 2013 in Xinxiang city, Henan province, Central China. *Parasite* 2016;23:30. doi: 10.1051/parasite/2016030.
9. Still GF. Observations on oxyuris vermicularis in children. *Br Med J* 1899;1:898-900. doi: 10.1136/bmj.1.1998.898.
10. Altun E, Avci V, Azatcam M. Parasitic infestation in appendicitis. A retrospective analysis of 660 patients and brief literature review. *Saudi Med J* 2017;38:314-8. doi: 10.15537/smj.2017.3.18061.
11. Chilkar S, Leelakumar V, Musthyala B. Enterobius vermicularis infestation with acute perforated suppurative appendicitis in a child: Cause or mere association?. *J Pediatr Infect Dis* 2016;11:19-22. doi: 10.1055/s-0036-1587598.
12. Fleming CA, Kearney DE, Moriarty P, Redmond HP, Andrews EJ. An evaluation of the relationship between Enterobius vermicularis infestation and acute appendicitis in a paediatric population--A retrospective cohort study. *Int J Surg* 2015;18:154-8. doi: 10.1016/j.ijso.2015.02.012.
13. Lala S, Upadhyay V. Enterobius vermicularis and its role in paediatric appendicitis: Protection or predisposition? *ANZ J Surg* 2016;86:717-9. doi: 10.1111/ans.13464.
14. Pehlivanoglu B, Aydın Türk B, İşler S, Özdaş S, Abeş M. Findings in appendectomies with enterobius vermicularis infection: Pinworm is not a cause of appendicitis. *Türkiye Parazitol Derg* 2019;43:21-5. doi: 10.4274/tpd.galenos.2019.6177.
15. Zachos K, Fouzas S, Kolonitsiou F, Skiadopoulos S, Gkentzi D, Karatza A, et al. Prediction of complicated appendicitis risk in children. *Eur Rev Med Pharmacol Sci* 2021;25:7346-53. doi: 10.26355/eurrev_202112_27428.
16. Corkum KS, Oyetunji TA, Grabowski JE, Rigsby CK, Lautz TB. Absolute neutrophil count as a diagnostic guide for the use of MRI in the workup of suspected appendicitis in children. *J Pediatr Surg* 2019;54:1359-64. doi: 10.1016/j.jpedsurg.2018.06.021.
17. Erginel B, Karli G, Baziki K, Berker N, Keskin E, Gün Soysal F. An evaluation of the efficacy of systemic immune-inflammation index in predicting enterobius-associated appendicitis preoperatively. *Cureus* 2023;15:e36733. doi: 10.7759/cureus.36733.
18. Dalbaşı E, Akgül ÖL. Are average platelet volume, red cell distribution width and platelet distribution width guiding markers for acute appendicitis treatment options? *Int J Clin Pract* 2021;75:e14232. doi: 10.1111/ijcp.14232.
19. Uludağ SS, Akıncı O, Güreş N, Tunç E, Erginöz E, Şanlı AN, et al. Effectiveness of pre-operative routine blood tests in predicting complicated acute appendicitis. *Ulus Travma Acil Cerrahi Derg* 2022;28:1590-6. doi: 10.14744/tjtes.2021.13472.
20. Özen FZ, Celep G. Clinicopathological assesment in patients with enterobius vermicularis infection. *Türkiye Parazitol Derg* 2023;47:93-9. doi: 10.4274/tpd.galenos.2023.02418.
21. Akkapulu N, Abdullazade S. Is Enterobius vermicularis infestation associated with acute appendicitis? *Eur J Trauma Emerg Surg* 2016;42:465-70. doi: 10.1007/s00068-015-0555-3.
22. Zdero M, Cabrera G, Ponce de León P, Nocito I, Echenique C. Parasitosis in an adult population with chronic gastrointestinal disorders. *Acta Gastroenterol Latinoam* 1997;27:67-73.
23. Tsiouris P, Galeas T, Moussia M, Sotiropoulou M, Michopoulos S, Kralios N. Two cases of eosinophilic gastroenteritis and malabsorption due to Enterobius vermicularis. *Dig Dis Sci* 2005;50:2389-92. doi: 10.1007/s10620-005-3069-8.
24. Konanahalli P, Menon P, Walsh MY, McCluggage WG. Enterobius vermicularis (pinworm) infestation of the vulva: Report of 2 cases of a pseudoneoplastic lesion mimicking squamous carcinoma. *Int J Gynecol Pathol* 2010;29:490-3. doi: 10.1097/PGP.0b013e3181d208fb.
25. Handa S, Moharana B, Jha V, Sharma S, Singh M, Gupta P. Enterobius vermicularis induced infectious keratitis following penetrating keratoplasty. *Indian J Ophthalmol* 2019;67:1738-40. doi: 10.4103/ijo.IJO_336_19.
26. Fan CK, Chuang TW, Huang YC, Yin AW, Chou CM, Hsu YT, et al. Enterobius vermicularis infection: Prevalence and risk factors among preschool children in kindergarten in the capital area, Republic of the Marshall Islands. *BMC Infect Dis* 2019;19:536. doi: 10.1186/s12879-019-4159-0.
27. Kucik CJ, Martin GL, Sortor BV. Common intestinal parasites. *Am Fam Physician* 2004;69:1161-8.