

See discussions, stats, and author profiles for this publication at: <https://www.researchgate.net/publication/379427912>

Enterobius vermicularis: A cause or an incidental finding in pediatric appendicitis?

Article in Turkish Journal of Pediatric Surgery · March 2024

DOI: 10.62114/JTAPS.2024.18

CITATION

1

READS

88

4 authors:



Gonca Gerçel

Istanbul Medeniyet University

43 PUBLICATIONS 97 CITATIONS

SEE PROFILE



Ali İhsan Anadolu

Lutfi Kırdar Kartal Education and Research Hospital

38 PUBLICATIONS 45 CITATIONS

SEE PROFILE



Osman Hakan Kocaman

Harran University

32 PUBLICATIONS 112 CITATIONS

SEE PROFILE



Cansu Yol

Istanbul University

10 PUBLICATIONS 29 CITATIONS

SEE PROFILE

Enterobius vermicularis: A cause or an incidental finding in pediatric appendicitis?

Gonca Gerçel^{1,2}, Ali İhsan Anadolu^{3,4}, Osman Hakan Kocaman^{5,6}, Cansu Yol⁷

Appendicitis is the most common surgical emergency in children. Appendicitis develops as a result of obstruction of the appendix vermiformis lumen, most commonly due to fecaliths and lymphoid hyperplasia and less frequently owing to intestinal parasite infections and tumors.^[1]

The most common parasites encountered in appendectomy specimens are Enterobius, Schistosoma, Taenia, and Ascaris.^[2,3] Occlusion of the appendix lumen due to the presence of parasite eggs, cysts, and trophozoites may cause right lower quadrant pain.^[4,5]

Enterobius vermicularis (*E. vermicularis*), also known as pinworm, affects more than 200 million people around the globe and is more common in children than in adults.^[6] *Enterobius vermicularis* is transmitted by the fecal-oral route and settles in the gastrointestinal tract of the human host.

Abstract

Objectives: This study aimed to investigate the incidence of *Enterobius vermicularis* (*E. vermicularis*) in appendectomy specimens and its contribution to the pathogenesis of appendicitis.

Patients and methods: The files of appendectomy specimens from patients who had *E. vermicularis* between June 2016 and June 2022 were reviewed retrospectively. The samples of patients whose appendectomy specimens showed *E. vermicularis* were analyzed in three groups according to the results of histopathological evaluation: reactive lymphoid hyperplasia, acute appendicitis, and perforated appendicitis.

Results: The files of 1,334 patients were examined, and *E. vermicularis* was found histopathological in 24 (1.8%) patients (15 males, 9 females; mean age: 11.2±2.9 years; range, 7 to 17 years). Histopathological examination of appendectomy specimens revealed reactive lymphoid hyperplasia in 15, acute appendicitis in six, and perforated appendicitis in three. Only neutrophil counts were significantly different in patients with reactive lymphoid hyperplasia and acute appendicitis ($p<0.05$).

Conclusion: The high rate of histopathological reactive lymph nodes in appendectomy specimens with *E. vermicularis* suggests that this parasite is found incidentally in the appendix. Differentiating enterobiasis from true appendicitis may prevent unnecessary appendectomies.

Keywords: Appendicitis, children, enterobiasis, *enterobius vermicularis*, histopathology.

Received: January 14, 2024

Accepted: March 13, 2024

Published online: March 27, 2024

Correspondence: Gonca Gerçel, MD.

E-mail: goncagercel@hotmail.com

¹Department of Pediatric Surgery, Şanlıurfa Training and Research Hospital, Şanlıurfa, Türkiye

²Department of Pediatric Surgery, İstanbul Sancaktepe Şehit Prof. Dr. İlhan Varank Training and Research Hospital, İstanbul, Türkiye

³Department of Pediatric Surgery, Mehmet Akif İnan Training and Research Hospital, Şanlıurfa, Türkiye

⁴Department of Pediatric Surgery, İstanbul Medeniyet University, Faculty of Medicine, Göztepe Prof. Dr. Süleyman Yalçın City Hospital, İstanbul, Türkiye

⁵Department of Pediatric Surgery, Harran University Faculty of Medicine, Şanlıurfa, Türkiye

⁶Department of Pediatric Surgery, İstanbul University Faculty of Medicine, İstanbul, Türkiye

⁷Department of Pathology, Mehmet Akif İnan Training and Research Hospital, Şanlıurfa, Türkiye

Citation:

Gerçel G, Anadolu AI, Kocaman OH, Yol C. Enterobius vermicularis: A cause or an incidental finding in pediatric appendicitis?. Turkish J Ped Surg 2024;38(1):7-12. doi: 10.62114/JTAPS.2024.18.

The role of *E. vermicularis* in the etiology of acute appendicitis is controversial; some authors advocate that the presence of *E. vermicularis* in the appendix may clinically imitate acute appendicitis, but it is most likely incidental.^[7] A careful histopathological examination may reveal helminths and their eggs in appendectomy specimens.^[8] In previous systemic reviews and meta-analyses, the prevalence of *E. vermicularis* in acute appendicitis samples was 4% (95% confidence interval 2-6).^[9] In this study, we

aimed to investigate the incidence of *E. vermicularis* in appendectomy specimens and its role in the pathogenesis of appendicitis.

PATIENTS AND METHODS

The files of the patients who underwent appendectomy at the Şanlıurfa Training and Research Hospital and Mehmet Akif İnan Training and Research Hospital, Department of Pediatric Surgery between June 2016 and June 2022 were reviewed retrospectively. Patients whose histopathological evaluation revealed *E. vermicularis* were included in the study. Patients who underwent incidental appendectomy were excluded from the study. The white blood cell (WBC), neutrophil, lymphocyte, and eosinophil counts, C-reactive protein (CRP) values, and histopathological evaluation results of the patients were compared. The samples of patients whose appendectomy specimens showed *E. vermicularis* were analyzed in three groups according to the results of histopathological evaluation: reactive lymphoid hyperplasia, acute appendicitis, and perforated appendicitis (Figure 1). Albendazole treatment was started in patients with *E. vermicularis* according to the outcome of pathology.

Statistical analysis

Statistical analysis was performed using IBM SPSS version 23.0 software (IBM Corp. Armonk, NY, USA). Descriptive analysis was expressed as mean $\pm$ standard deviation (SD). Since the sample size was small, the Shapiro-Wilk test was used to evaluate the normal distribution. One-way analysis of variance and Student's t-test were used for comparisons between groups. A p-value <0.05 was considered statistically significant.

RESULTS

This study group examined 1,334 patients who underwent surgery with a clinical diagnosis of acute appendicitis, and *E. vermicularis* was histopathologically detected in the appendectomy specimens in 24 (1.8%) patients (15 males, 9 females; mean age: 11.2 ± 2.9 years; range, 7 to 17 years). There was a significant difference between the ages of the patients and their pathological diagnoses ($p < 0.05$).

Histopathological examination of appendectomy specimens revealed reactive lymphoid hyperplasia

in 15 (62.5%), acute appendicitis in six (25%), and perforated appendicitis in three (12.5%). The histopathological results and demographic characteristics of the patients are shown in Table 1. However, histopathologic examination of appendectomy specimens of children not infected with *E. vermicularis* revealed reactive lymphoid hyperplasia in 101 (7.7%), acute appendicitis in 976 (74.5%), and perforated appendicitis in 233 (17.8%).

In the complete blood count parameters of the patients, the WBC value was $8.70 \pm 3.21 \times 10^3/\mu\text{L}$ and within normal limits in patients with reactive lymphoid hyperplasia, $12.74 \pm 4.8 \times 10^3/\mu\text{L}$ in patients with acute appendicitis, and $24.87 \pm 0.30 \times 10^3/\mu\text{L}$ in patients with perforated appendicitis. While there was no significant difference between patients with reactive lymphoid hyperplasia and patients with acute appendicitis, WBC was significantly higher in patients with perforated appendicitis ($p < 0.05$).

The neutrophil level was $4.70 \pm 1.40 \times 10^3/\mu\text{L}$ in patients with reactive lymphoid hyperplasia, $9.88 \pm 1.38 \times 10^3/\mu\text{L}$ in patients with acute appendicitis, and $21.74 \pm 0.36 \times 10^3/\mu\text{L}$ in patients with perforated appendicitis. Neutrophil values were significantly different between all three groups ($p < 0.001$).

When lymphocyte values were compared, they were found to be $3.07 \pm 0.06 \times 10^3/\mu\text{L}$ in patients with reactive lymphoid hyperplasia, $2.05 \pm 1.14 \times 10^3/\mu\text{L}$ in patients with acute appendicitis, and $0.54 \pm 0.01 \times 10^3/\mu\text{L}$ in patients with perforated appendicitis. There was a significant difference between the groups ($p < 0.05$).

The eosinophil values of the patients were $0.18 \pm 0.01 \times 10^3/\mu\text{L}$ in patients with reactive lymphoid hyperplasia, $0.24 \pm 0.18 \times 10^3/\mu\text{L}$ in patients with acute appendicitis, and $0.01 \pm 0.0 \times 10^3/\mu\text{L}$ in patients with perforated appendicitis. There was no significant difference between the groups ($p > 0.05$), but when we compared the groups among themselves, there was no significant difference between patients with reactive lymphoid hyperplasia and patients with acute appendicitis, while it was found to be significantly lower in patients with perforated appendicitis compared to the previous two groups ($p < 0.05$).

When CRP values were compared, they were 0.51 ± 0.42 mg/dL in patients with reactive lymphoid hyperplasia, 1.15 ± 1.22 mg/dL in patients with acute appendicitis, and 6.06 ± 0.06 mg/dL in patients with perforated appendicitis. There was an exceedingly

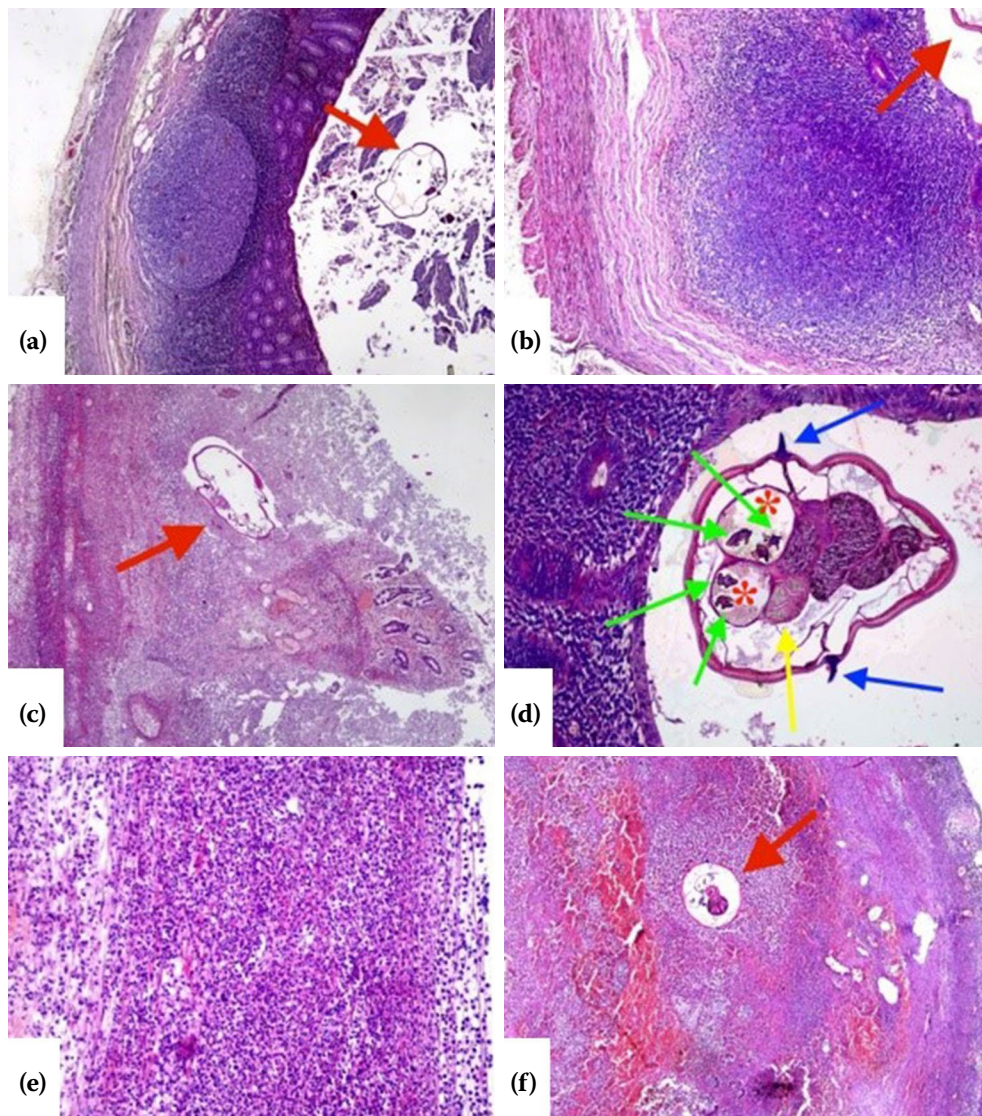

Figure 1. *Enterobius vermicularis* infestation in the appendix. (a, b) *Enterobius vermicularis* (red arrow) detected in the lumen of the appendix showing reactive lymphoid hyperplasia (H&E, $\times 40$ and H&E, $\times 100$, respectively). (c) In a case of phlegmonous appendicitis characterized by dense neutrophilic infiltration throughout the whole wall, *E. vermicularis* (red arrow) was observed in the submucosa of the appendix (H&E, $\times 40$). (d) High-power images of cross sections of *E. vermicularis* in a female adult with the presence of alae (blue arrow), intestine (yellow arrow), and eggs (green arrow) containing ovaries (red star; H&E, $\times 200$). (e) Gangrenous appendicitis characterized by intense neutrophilic infiltration and necrotic destruction in all wall layers (H&E, $\times 200$). (f) *Enterobius vermicularis* (red arrow) invading the appendix wall in a case of gangrenous appendicitis (H&E, $\times 40$).

significant difference between the groups ($p < 0.001$). When we compared the groups themselves, there was no significant difference between patients with reactive lymphoid hyperplasia and patients with acute appendicitis ($p < 0.05$), but it was found to

be significantly higher in patients with perforated appendicitis than in the previous two groups ($p < 0.001$).

All patients with *E. vermicularis* detected in appendectomy specimens were treated with 200 mg albendazole twice daily at one-week intervals.

TABLE 1
Demographic and laboratory characteristics of the patients

	Reactive lymphoid hyperplasia		Acute appendicitis		Perforated appendicitis		
	n	Mean±SD	n	Mean±SD	n	Mean±SD	p
Age (year)		12.3±3.1		9±1.4		10±1	0.044
Sex							0.357
Male	9		3		3		
Female	6		3		0		
White blood cell (10 ³ /μL)		8.70±3.21		12.74±4.8		24.87±0.30*	<0.05
Neutrophil (10 ³ /μL)		4.70±1.40		9.88±1.38		21.74±0.36**	<0.001
Lymphocyte (10 ³ /μL)		3.07±0.06		2.05±1.14		0.54±0.01*	<0.05
Eosinophil (10 ³ /μL)		0.18±0.01		0.24±0.18		0.01±0.0*	<0.05
C-reactive protein (mg/dL)		0.51±0.42		1.15±1.22		6.06±0.06†,‡	<0.001

* p<0.05 with respect to reactive lymphoid hyperplasia and acute appendicitis groups; ** p<0.001 with respect to reactive lymphoid hyperplasia and acute appendicitis groups; † p<0.001 with respect to reactive lymphoid hyperplasia group; ‡ p<0.05 with respect to acute appendicitis group.

An appointment in the first week was scheduled for all the patients in the pediatric surgery outpatient clinic setting after the appendectomy, and in case of any complaints that would arise afterward, they were recommended to present to the emergency service anytime. Thus far, a late complication was observed in only one patient who was operated on for perforated appendicitis, in which an intra-abdominal abscess was detected in the third week after the operation, and it was treated with percutaneous drainage with appropriate antibiotic therapy. *Escherichia coli* was found in the abscess culture, and no *E. vermicularis* was detected by direct microscopy.

DISCUSSION

Enterobius vermicularis is an endemic disease encountered in developing countries, particularly in rural areas.^[10] It is one of the most common helminthic infections in humans; approximately half of the children aged between five and 10 years of age are affected, and 4% of these children have appendix infestation.^[11] In this study, 62.5% of the patients were younger than 10 years old.

In a review study by Taghipour et al.,^[9] the frequency of *E. vermicularis* in appendectomy specimens was found to be in the range of 2 to 8%. In several studies involving pediatric patient groups, the rate of *E. vermicularis* was reported to be 1.07 to 7%.^[12-15] In this study, we found a rate of 1.8%, similar to the literature. In addition to the articles

stating that *E. vermicularis* is equally common in both sexes, there are also studies stating that it is more common in females.^[16,17] In this study, it was found 1.6 times more frequently in males, akin to the study of Yıldız et al.^[14] This is because the city where the study was conducted is in a rural area, and male children are more involved in life.

The presence of parasites in the appendix lumen may cause various pathological conditions, including lymphoid hyperplasia mimicking appendicitis.^[17,18] Previous studies have described the phenomenon of "appendix colic," in which physical obstruction of the appendix lumen by *E. vermicularis* causes symptoms and signs similar to those in acute appendicitis.^[13]

In recent years, lymphoid follicles have been accepted as a part of functional appendix histology due to their important role in the intestinal immune system.^[19] It was assumed that *E. vermicularis* instigated appendicitis by blocking the lumen, although only 23 to 71% of the pathology samples showed inflammation histologically.^[11] Sousa et al.^[12] concluded that *E. vermicularis* causes neutrophils to accumulate in the submucosa and muscularis mucosa, possibly leading to pain symptoms and clinical suspicion of appendicitis. Additionally, they detected the presence of inflammation in 64.8% of pathology samples; however, in our series, the rate of inflammation (acute and perforated appendicitis) detected in the pathology samples with *E. vermicularis* was only 37.5%. Again, in our study, patients with

reactive lymphoid hyperplasia had normal WBC, neutrophil count, and CRP values, which are common inflammation markers. This suggests that inflammation in appendectomy specimens is due to secondary causes, such as fecalith and bacteria, rather than the presence of *E. vermicularis* invading the appendix lumen. The perforation rate of 12.5% that we found in our patients was similar to that of Alemayehu et al.^[20]

If *E. vermicularis* is detected during appendectomy or in the examination of pathology specimens, anthelmintic treatment should promptly be initiated.^[7] It is important to diagnose and treat this clinical entity, particularly after perforated appendicitis, as there is an elevated risk of *E. vermicularis* contamination of the abdominal cavity.^[12] In this study, *E. vermicularis* was not detected in the direct microscopy of the abscess fluid obtained from the percutaneous drainage fluid of our patient, who developed intra-abdominal abscess three weeks after an appendicitis perforation. This leads us to believe that abscess formation is a bacterial infection secondary to a perforation rather than an *E. vermicularis* infestation.

Common medical treatment modalities for *E. vermicularis* are mebendazole, albendazole (200 mg doses, a single dose one week apart), and pyrantel pamoate (10 mg/kg single doses two weeks apart). These are safe and effective drugs with 90 to 100% cure rates.^[21] As suggested in the literature, we followed the same protocol and gave albendazole 200 mg in single doses repeated after one week to our patients and did not see any complications related to *E. vermicularis* in the postoperative period.

The study has a few limitations, such as being retrospective in design, having a small sample size, and having a sample evaluation of pathology specimens by different pathologists. Increasing the number of samples, working with a single pathologist, and performing long-term follow-up of patients may provide us with more detailed information in future studies.

In conclusion, the high rate of reactive lymphoid hyperplasia in appendectomy specimens with *E. vermicularis* makes us assume that this parasite is found in the appendix by chance rather than being a solid factor in the etiology of appendicitis. Since *E. vermicularis* can be treated with oral

anthelmintic drugs, distinguishing enterobiasis from true acute appendicitis in patients presenting with right lower quadrant pain may prevent unnecessary appendectomies. Furthermore, nonoperative treatment has recently come to the fore in the treatment of acute appendicitis. With an early diagnosis of *E. vermicularis* in such patients, the addition of anthelmintic drugs to medical treatment may increase the success of management.

Ethics Committee Approval: The study protocol was approved by the Harran University Clinical Research Ethics Committee (date: 03.10.2022, no: HRÜ/22.19.16). The study was conducted in accordance with the principles of the Declaration of Helsinki.

Patient Consent for Publication: A written informed consent was obtained from the parents and/or legal guardians of the patients.

Data Sharing Statement: The data that support the findings of this study are available from the corresponding author upon reasonable request.

Author Contributions: Study idea/concept: G.G., A.İ.A., O.H.K.; Design and writing the article, references: G.G., O.H.K.; Data collection and/or processing/materials: G.G., A.İ.A., C.Y.; Literature review: G.G.; Critical review: G.G., O.H.K.; Control/ supervision: O.H.K.

Conflict of Interest: The authors declared no conflicts of interest with respect to the authorship and/or publication of this article.

Funding: The authors received no financial support for the research and/or authorship of this article.

REFERENCES

1. Eslahi AV, Olfatfar M, Houshmand E, Abdoli A, Bijani B, Hashemipour S, et al. Parasites in surgically removed appendices as a neglected public health concern: A systematic review and meta-analysis. *Pathog Glob Health* 2022;116:341-55. doi: 10.1080/20477724.2021.2008701.
2. Thanikachalam MP, Kasemsuk Y, Mak JW, Sharifah Emilia TS, Kandasamy P. A study of parasitic infections in the luminal contents and tissue sections of appendix specimens. *Trop Biomed* 2008;25:166-72.
3. Akbulut S, Tas M, Sogutcu N, Arikanoğlu Z, Basbug M, Ulku A, et al. Unusual histopathological findings in appendectomy specimens: A retrospective analysis and literature review. *World J Gastroenterol* 2011;17:1961-70. doi: 10.3748/wjg.v17.i15.1961.
4. Tayfur M, Balci MG. Pathological changes in appendectomy specimens including the role of parasites: A retrospective study of 2400 cases of acute appendicitis. *Niger J Clin Pract* 2019;22:270-5. doi: 10.4103/njcp.njcp_271_18.
5. Sarici B, Akbulut S, Ozcan M, Demyati K, Samdanci E. Unusual infectious agents detected in appendectomy specimens: A retrospective analysis of 42 cases. *Turk J Surg* 2020;36:291-6. doi: 10.47717/turksurg.2020.4713.

6. Pehlivanoglu B, Aydın Türk B, İşler S, Özdaş S, Abeş M. Findings in appendectomies with enterobius vermicularis infection: Pinworm is not a cause of appendicitis. *Türkiye Parazitol Derg* 2019;43:21-5. doi: 10.4274/tpd.galenos.2019.6177.
7. Yabanoğlu H, Aytaç HÖ, Türk E, Karagülle E, Çalışkan K, Belli S, et al. Parasitic infections of the appendix as a cause of appendectomy in adult patients. *Türkiye Parazitol Derg* 2014;38:12-6. doi: 10.5152/tpd.2014.3217.
8. Chernysheva ES, Morshneva ES. Morphological diagnosis of various helminthiases during analysis of surgical specimens of appendices. *Arkh Patol* 2002;64:37-41. Russian.
9. Taghipour A, Olfatifar M, Javanmard E, Norouzi M, Mirjalali H, Zali MR. The neglected role of *Enterobius vermicularis* in appendicitis: A systematic review and meta-analysis. *PLoS One* 2020;15:e0232143. doi: 10.1371/journal.pone.0232143.
10. Zakaria OM, Zakaria HM, Daoud MY, Al Wadaani H, Al Buali W, Al-Mohammed H, et al. Parasitic infestation in pediatric and adolescent appendicitis: A local experience. *Oman Med J* 2013;28:92-6. doi: 10.5001/omj.2013.25.
11. Ball N, Newsom D. Needles in the haystack: *Enterobius vermicularis* in the appendix. *J Paediatr Child Health* 2019;55:1501-2. doi: 10.1111/jpc.14564.
12. Sousa J, Hawkins R, Shenoy A, Petroze R, Mustafa M, Taylor J, et al. *Enterobius vermicularis*-associated appendicitis: A 22-year case series and comprehensive review of the literature. *J Pediatr Surg* 2022;57:1494-8. doi: 10.1016/j.jpedsurg.2021.09.038.
13. Lala S, Upadhyay V. *Enterobius vermicularis* and its role in paediatric appendicitis: Protection or predisposition? *ANZ J Surg* 2016;86:717-9. doi: 10.1111/ans.13464.
14. Yıldız T, İlçe Z, Turan G, Bozdağ Z, Elmas B. Çocuk apandisitlerinin etyolojisinde parazitler. *Türkiye Parazitol Derg* 2015;39:190-3. doi: 10.5152/tpd.2015.3737.
15. Fleming CA, Kearney DE, Moriarty P, Redmond HP, Andrews EJ. An evaluation of the relationship between *Enterobius vermicularis* infestation and acute appendicitis in a paediatric population--A retrospective cohort study. *Int J Surg* 2015;18:154-8. doi: 10.1016/j.ijssu.2015.02.012.
16. Wiebe BM. Appendicitis and *enterobius vermicularis*. *Scand J Gastroenterol* 1991;26:336-8. doi: 10.3109/00365529109025051.
17. Dahlstrom JE, Macarthur EB. *Enterobius vermicularis*: A possible cause of symptoms resembling appendicitis. *Aust N Z J Surg* 1994;64:692-4. doi: 10.1111/j.1445-2197.1994.tb02059.x.
18. da Silva DF, da Silva RJ, da Silva MG, Sartorelli AC, Rodrigues MA. Parasitic infection of the appendix as a cause of acute appendicitis. *Parasitol Res* 2007;102:99-102. doi: 10.1007/s00436-007-0735-0.
19. Kooij IA, Sahami S, Meijer SL, Buskens CJ, Te Velde AA. The immunology of the vermiform appendix: A review of the literature. *Clin Exp Immunol* 2016;186:1-9. doi: 10.1111/cei.12821.
20. Alemayehu H, Snyder CL, St Peter SD, Ostlie DJ. Incidence and outcomes of unexpected pathology findings after appendectomy. *J Pediatr Surg* 2014;49:1390-3. doi: 10.1016/j.jpedsurg.2014.01.005.
21. St Georgiev V. Chemotherapy of enterobiasis (oxyuriasis). *Expert Opin Pharmacother* 2001;2:267-75. doi: 10.1517/14656566.2.2.267.