

Protective effect of hyperbaric oxygen treatment on rat intestinal mucosa after mesenteric ischaemia and reperfusion

Kurtuluş Açiksari¹, Seracettin Eğin², Gülçin Hepgül³, Bengüsu Mirasoğlu⁴, Gamze Tanriverdi⁵, Devrim S Kanber⁶, Sibel Demirci⁵, Halil Doğan⁷, Doğan N Özüçelik⁸, Akın S Toklu⁴, İsmail Seçkin⁵, Hakan T Yanar⁹

¹ Department of Emergency Medicine, Faculty of Medicine, Istanbul Medeniyet University, Istanbul, Turkey

² Department of General Surgery, MoH Okmeydanı Training and Research Hospital, Istanbul, Turkey

³ Department of General Surgery, Bağcılar Training and Research Hospital, Istanbul, Turkey

⁴ Department of Underwater and Hyperbaric Medicine, Faculty of Medicine, Istanbul University, Istanbul, Turkey

⁵ Department of Histology and Embryology, Cerrahpaşa Faculty of Medicine, Istanbul University, Istanbul, Turkey

⁶ Department of Biophysics, Cerrahpaşa Faculty of Medicine, Istanbul University, Istanbul, Turkey

⁷ Department of Emergency Medicine, MoH Bakirkoy Dr. Sadi Konuk Training and Research Hospital, Istanbul, Turkey

⁸ Health Sciences Faculty, Istanbul University, Istanbul, Turkey

⁹ Department of General Surgery, Istanbul Faculty of Medicine, Istanbul University, Istanbul, Turkey

Corresponding author: Assistant Professor Kurtuluş Açiksari, Department of Emergency Medicine, Faculty of Medicine, Istanbul Medeniyet University, Istanbul, Turkey

kurtulus.aciksari@medeniyet.edu.tr

Key words

Mesenteric ischaemia; Ischaemia-reperfusion injury; Histology; Experimental study

Abstract

(Açiksari K, Eğin S, Hepgül G, Mirasoğlu B, Tanriverdi G, Kanber DS, Demirci S, Doğan H, Özüçelik DN, Toklu AS, Seçkin I, Yanar HT. Protective effect of hyperbaric oxygen therapy on rat intestinal mucosa after mesenteric ischaemia and reperfusion. *Diving and Hyperbaric Medicine*. 2019 December 20;49(4):253–258. doi: 10.28920/dhm49.4.253-258. PMID: 31828743.)

Introduction: Mesenteric ischaemia results from a lack of adequate blood flow to and oxygenation of the mesentery and intestines. The aim of the present study was to evaluate the effect of hyperbaric oxygen treatment (HBOT) on the healing process in intestinal mucosa of rats undergoing mesenteric ischaemia and reperfusion.

Methods: Thirty-two Wistar-Albino rats were divided into four groups of eight: 1) ischaemia/reperfusion (I/R); 2) sham operation; 3) I/R+HBOT started 6 hours after reperfusion; 4) I/R+HBOT started 12 hours after reperfusion. In the I/R groups, a vascular clamp was placed across the superior mesenteric artery to occlude arterial circulation for 60 minutes, followed by reperfusion. A dose of HBOT consisted of 100% oxygen breathing for 90 minutes at 2.5 atmospheres absolute pressure. Thirteen doses of HBOT were administered after ischaemia. The rats were sacrificed on the eighth day, and their intestinal tissues were harvested for histopathologic analysis. The tissue levels of catalase, malondialdehyde, and glutathione were determined.

Results: The histopathological scores (HSCORE) were consistent with macroscopic examinations. The scores were significantly higher (worse) in Group 1 compared to Group 2, Group 3, and Group 4 (for all comparisons, $P < 0.05$).

Group 4's HSCORE was significantly higher than those of Group 2 and Group 3 (for both comparisons $P < 0.05$). Group 3's HSCOREs were only marginally higher than Group 2. Group 3 exhibited higher glutathione levels than Group 1 ($P < 0.05$). There were no significant differences across the groups with respect to malondialdehyde and catalase levels.

Conclusion: A beneficial effect of HBOT was observed on oxidative stress and inflammation in acute mesenteric ischaemia-reperfusion.

Introduction

Mesenteric ischaemia is caused by an insufficient blood flow and oxygenation through the mesentery and intestines. Acute mesenteric ischaemia (AMI) followed by reperfusion leads to ischemia reperfusion (I/R) injury and is a very serious life-threatening syndrome that can cause disseminated tissue injury or multi-organ failure.

One per thousand cases seen at emergency departments in Europe and the USA are AMI events.¹ The occurrence of AMI is increasing in parallel to the increase in the prevalence of co-morbid diseases in an aging population. Pre-existing diseases worsen the prognosis in intestinal necrosis.² If AMI is not treated, it may result in infarction of the mesenteric region, intestinal necrosis, augmented inflammatory responses, and death. Through early intervention this process

might be stopped and reversed, though reperfusion itself can be associated with injury. The diagnosis of AMI is difficult and failure to diagnose it before the development of intestinal necrosis is responsible for its high mortality rate.³⁻⁵

Hyperbaric oxygen treatment (HBOT) is used for the treatment of various diseases such as carbon monoxide poisoning, decompression illness, osteomyelitis, and diabetic foot wounds.⁶ HBOT entails 100% oxygen inhalation for periods of 1–2 hours intermittently under a higher than normal ambient pressure. This increases the dissolved oxygen concentration within arterial blood and, hence, increases oxygen diffusion rates in tissues with poor perfusion.⁷ Recently, it has been found that it may have a protective effect in central nervous system ischaemic conditions such as stroke,⁸ acute cerebral ischaemia,⁹ and in cardiovascular ischaemic events.^{10,11}

The aim of this study was to evaluate the effect of HBOT on the healing process of intestinal mucosa of rats undergoing mesenteric ischaemia and reperfusion procedures.

Materials and methods

STUDY DESIGN AND SETTINGS

This study was conducted at the Experimental Medical Center of Istanbul University after approval from the local ethical committee for animal studies of the same institution (Process number: 96, 2013). HBOT was conducted under the supervision of an underwater medicine expert from Istanbul University's Underwater Medicine Department.

EXPERIMENTAL ANIMALS

Thirty-two male Wistar-Albino rats, each weighing between 250 and 300 g, were included. They were housed in stainless steel cages at a constant temperature (22°C) and a 12-h day/night cycle. The rats were fasted but had free access to water the night before the experiment. They were fed commercial rat chow and accessed water *ad libitum* at other times.

INTESTINAL ISCHAEMIA / REPERFUSION (I/R) MODEL

Rats were anaesthetized using 0.1 ml·100g⁻¹ intraperitoneal ketamine hydrochloride 50 mg·ml⁻¹ and xylazine hydrochloride 20 mg·ml⁻¹ mixed at a ratio of 2:1 respectively. After anaesthesia a 4 cm median laparotomy incision was made aseptically. The small intestine was exposed and the mesenteric artery was located and isolated without harming the mesenteric vein. The mesenteric artery was obstructed with a vascular clamp (ischaemic process). After clamping the artery, the small intestine was placed into the abdominal cavity again for 60 minutes and the surgical wound was stitched using 4-0 monofibre nylon stitches. After 60 minutes of ischaemia the abdominal cavity was reopened, and the vascular clamp was removed, starting the reperfusion

process. At this time, the abdomen was again closed with 4-0 monofibre nylon until the experiment was completed.

HYPERBARIC OXYGEN TREATMENT

HBOT was administered in an experimental hyperbaric chamber as follows. The rats were pressurized over 15 minutes to 2.5 atmospheres absolute (atm abs) pressure. They breathed 100% oxygen at this pressure for 90 minutes before being decompressed back to 1 atm abs over 15 minutes. Every treatment commenced at the same hour in the morning (10:00 AM) in order to minimize any effect of biological rhythm changes. Rats receiving HBOT underwent a seven day course as follows: three sessions per day in the first two days (starting at six or 12 hours after reperfusion on day one as above); two sessions per day in the third and fourth days, and one session in each of the subsequent three days.

EXPERIMENTAL GROUPS

The animals were divided into four groups consisting of equal numbers of rats ($n = 8$).

Group 1, Ischaemia/reperfusion (I/R): Ischaemia and reperfusion procedures were performed without HBOT.

Group 2, Sham operation: Small intestines were exposed, and mesenteric arteries were located and dissected. When the process ended, the abdomen was stitched with 4-0 monofibre nylon stitches and remained stitched until the experiment was completed.

Group 3, I/R + HBOT started 6 h after reperfusion: HBOT was initiated 6 h after the beginning of reperfusion. All animals in this group received HBOT for seven days.

Group 4, I/R + HBOT started 12 h after reperfusion: HBOT was initiated 12 h after the beginning of reperfusion. All animals in this group also received HBOT for seven days.

COLLECTION OF SAMPLES

All rats were sacrificed on the eighth day by administering an excessive amount of an anaesthetic into the heart (2 ml of ketamine hydrochloride 50 mg·ml⁻¹). Ten centimetres of small intestine proximal to the ileocaecal area was removed for histopathological analysis.

HISTOLOGICAL PREPARATION

Histopathology was conducted with the laboratory staff blinded to the study groups. One centimetre segments from the third, fifth, and seventh cm of the 10 cm small intestine specimen were placed in 10% neutral buffered formalin for at least 24 h. Paraffin-embedded cross-sections (3 mm) were stained with hematoxylin-eosin (H + E) and Azan.

Table 1Scoring system for I/R injury as described by Verhaegh et al.¹²

Grade	Appearance
0	Normal mucosa
1	Subepithelial Gruenhagen space capillary congestion
2	Extension of subepithelial space with moderate epithelial lifting
3	Massive epithelial lifting down the sides of villi, few tips denuded
4	Denuded villi
5	Loss (destruction) of villi, haemorrhage
6	Crypt layer injury
7	Transmucosal infarction
8	Transmural infarction

I/R INJURY HISTOLOGY

Specimens were evaluated and photographed by a bright field microscope (Olympus BX61, Tokyo, Japan) under magnifications of 10 or 20 times (see figure captions). Histopathologic changes were evaluated by a single independent assessor blinded to study group. The degree of I/R injury was scored on a scale from 0–8 as described by Verhaegh et al.¹² (Table 1).

ANTIOXIDANT / OXIDATIVE STRESS MARKERS

Tissue specimens were weighed and homogenized in cold 0.1 M phosphate buffer (pH 7.4) using an automatic homogenizer. The homogenates were then centrifuged at 15,000 rpm at 4°C for 15 min. Clear supernatants were used for the catalase (CAT), glutathione (GSH), and malondialdehyde (MDA) assays. Tissue protein levels were also measured at this step using the method described by Lowry et al.¹³

Catalase enzyme converts hydrogen peroxide to water and oxygen. Catalase activity was measured by the Aebi method.¹⁴ This method is based on the hydrolyzation of H₂O₂ and reduced absorbance at 240 nm. The results are expressed as U·mg⁻¹ of protein tissue.

Malondialdehyde (MDA) is a product of lipid peroxidation. Tissue MDA assays were performed according to the method described by Ohkawa et al.¹⁵ MDA reacts with thiobarbituric acid under acidic conditions at 95°C, forming a pink complex that absorbs at 532 nm. 1,1,3,3-tetraethoxypropane was used as the standard. The results are expressed in nmol·ml⁻¹.

Glutathione (GSH) levels were determined according to Beutler's method using Ellman's reagent.¹⁶ The procedure is based on the reduction of Ellman's reagent by sulfhydryl groups to form 5,5'-dithiobis (2-nitrobenzoic acid) with an intense yellow colour, measured spectrophotometrically at 412 nm. The results were expressed as nmol·mg⁻¹ of protein.

Table 2

Histopathological scoring of intestinal injuries by experimental group. Group 1 = I/R injury. Group 2 = sham operation. Group 3 = I/R + HBOT started at 6 hours after I/R. Group 4 = I/R + HBOT started at 12 hours after I/R. * = *P* < 0.005 compared to Group 1. # = *P* < 0.005 difference with Group 4

Group	Mean (SD)	Median	Range
1	7.0 (0.5)	7.1	6.4–7.8
2	0.3 (0.2)*#	0.3	0.0–0.6
3	0.4 (0.3)*#	0.3	0.0–1.0
4	1.1 (0.7)*	1.1	0.2–2.4

STATISTICAL ANALYSIS

The distribution of the variables was tested using the Kolmogorov Smirnov test. Descriptive statistics included mean, standard deviation, median, maximum and minimum values where appropriate. Kruskal-Wallis and Mann-Whitney U tests were used for the analysis of quantitative data. Sample size was determined based on an anticipated effect of HBOT derived from similar study by Bertolotto et al.¹⁷ With alpha set at 0.05 and with eight rats per group the study power was 86%. SPSS 22.0 software package (IBM, New York, USA) was used for all statistical analyses.

Results**HISTOPATHOLOGICAL FINDINGS**

The histopathological scores (HSCORE) of the intestinal injuries are shown in Table 2. HSCOREs were significantly higher (worse) in Group 1 compared to Groups 2, 3, and 4 (*P* < 0.05). Group 4's HSCORE was significantly higher than those of Group 2 and Group 3 (*P* < 0.05). There was a small but significant difference between Group 2 and 3 (the latter being higher) (*P* < 0.05). Initial HBOT at 6 h after I/R injury (Group 3) resulted in a better HSCORE when compared to HBOT started at 12 h (Group 4).

The histological examination of Group I (I/R) demonstrated injured intestinal mucosae with moderate epithelial lifting, destruction or loss of villi, haemorrhage and also crypt layer injuries (Figure 1 a, b, c, d). Normal histological structures were observed in Group II (sham operation) (Figure 2 a, b, c, d). Group III (I/R + HBO at 6 hours) (Figure 3 a, b, c, d), and Group IV (I/R + HBO at 12 hours) (Figure 4 a, b, c, d) exhibited near normal intestinal mucosae, intact villi and epithelial layers with the goblet cells between columnar epithelial cells.

BIOCHEMICAL ANALYSIS

Oxidative stress marker assays are presented in Table 3. There were no differences between the study groups with respect to MDA and CAT levels that reached statistical significance. A significant difference was found between Group 1 and Group 3 with respect to GSH levels (*P* < 0.05). In Groups 3 and 4 there were increases in GSH

Figure 1

Group 1 – I/R group. Injured intestinal mucosae with moderate epithelial lifting, loss of villi, haemorrhage and also crypt layer injuries. Panels A, B, C 10 x magnification; panel D 20 x magnification

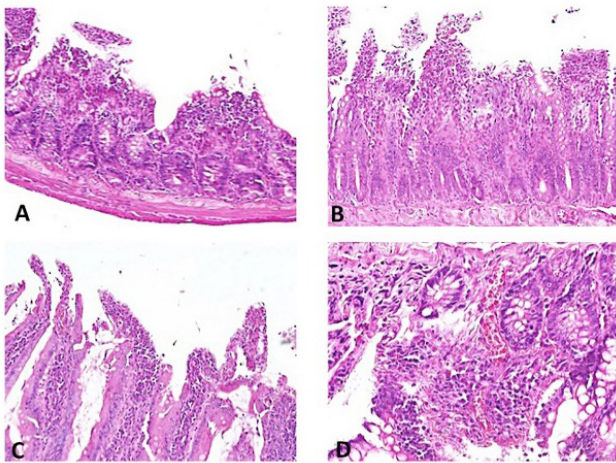

**Figure 2**

Group 2 – sham operation. Normal intestinal mucosae with intact villi and epithelial layers. Goblet cells easily seen between the columnar epithelial cells. Panels A, B 10 x magnification; panels C, D 20 x magnification

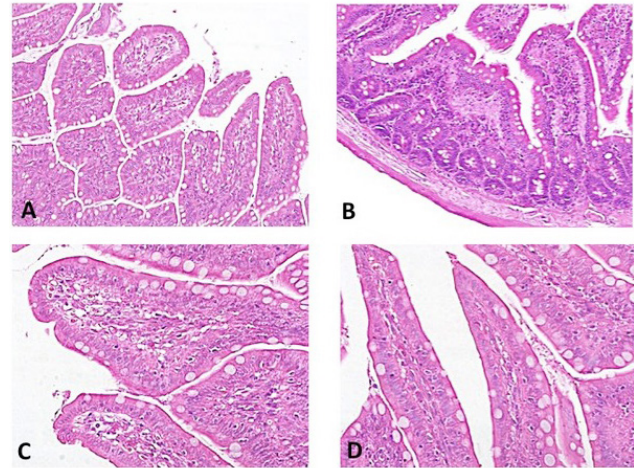

**Figure 3**

Group 3 – I/R+HBO at 6 h. Normal intestinal mucosae similar to the sham group. Intact villi and epithelial layers with goblet cells easily seen. Panel A 10 x magnification; panels B, C, D 20 x magnification

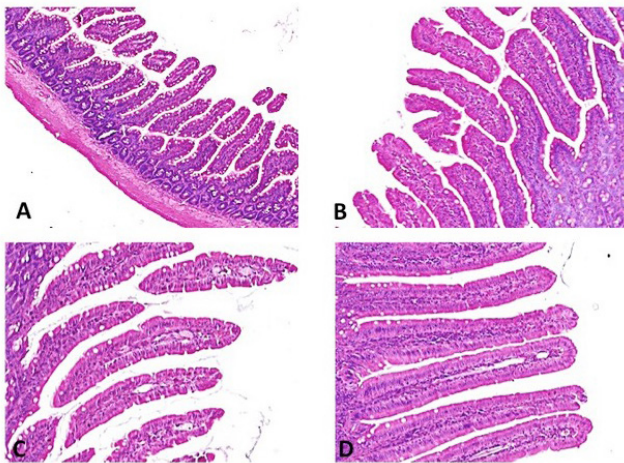

**Figure 4**

Group 4 – I/R+HBO at 12 h. Normal intestinal mucosae similar to the sham group. Intact villi and epithelial layers with goblet cells easily seen. Panel A 10 x magnification; panels B, C, D 20 x magnification



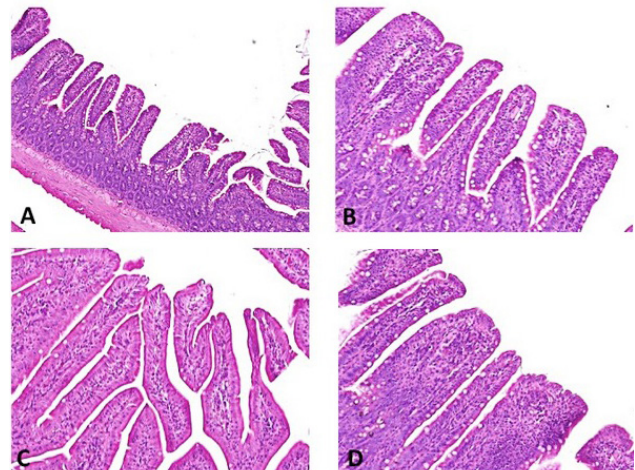

levels and CAT enzyme activity compared to the other groups (Group 3 > Group 4). The tissue MDA levels in Groups 3 and 4 were higher than the other groups. However, these differences did not reach statistical significance.

Discussion

HBOT significantly decreased intestinal damage in this animal model of I/R injury. In particular, HBOT initiated 6 h following the I/R injury markedly reduced histological damage scores compared to the untreated I/R group. In addition, there were increased levels of GSH and CAT enzyme activity in the HBOT groups, suggesting that HBOT

positively affected antioxidant capacity, though at different levels.

It is thought that HBOT after I/R may ameliorate both ischaemia and the adverse effects of reperfusion.¹⁸ The beneficial effects of high oxygen concentration on ischaemic or I/R damage have inspired many studies over the years. In experimental studies, intraluminal oxygen administration was tried before the use of HBOT in this area. In a 1976 study using rats, it was found that mortality rates decreased by 50% when oxygen was administered into the lumen of ischaemic intestine. The authors suggested that the administration of intraluminal oxygen to protect the mucosal integrity until

Table 3

Mean (SD) assays of glutathione, malonaldehyde and catalase in intestinal tissue by experimental group. Group 1 = I/R injury. Group 2 = sham operation. Group 3 = I/R + HBOT started at 6 h after I/R. Group 4 = I/R + HBOT started at 12 h after I/R. * = $P < 0.05$ compared to Group 1

Group	Glutathione nmol·mg ⁻¹ protein	Malondialdehyde nmol·ml ⁻¹	Catalase U·mg ⁻¹ protein
1	11.50 (7.43)	1.39 (1.13)	2.47 (0.59)
2	16.00 (5.46)	1.32 (1.33)	1.96 (2.04)
3	36.00 (26.69)*	2.72 (1.33)	6.84 (5.49)
4	25.33 (11.57)	2.71 (0.83)	2.47 (1.30)

sufficient blood flow was restored would increase survival rates in humans.¹⁹

A beneficial effect of HBOT in ischaemic or I/R injuries has been demonstrated in different tissues and organs.^{20–22} In our study, we found that HBOT initiated 6 h after reperfusion of ischaemic bowel was more protective than the same treatment initiated after 12 h. Whether even earlier initiation of HBOT after the injury might be more beneficial requires additional study.

Although there are small number of reports of a beneficial effect of HBOT in the treatment of ischaemia and ischaemic ulcers at colonic anastomoses following the resection of colon, data describing HBOT for the treatment of these conditions in humans are scarce.^{23,24} Thus, defining an HBOT paradigm for optimum benefit needs further study on different injury types and patient age groups, including patients with comorbidities. However, for the treatment of I/R injuries, HBOT might be an alternative or adjunct to conventional treatment choices.

The evaluation of the GSH and CAT levels of Group 3 suggested that HBOT at 6 h increased antioxidant levels/activity more than the same treatment administered at 12 h. It was thought that HBOT started after 12 h might have prevented the necessary responses from occurring since, by that time, the critical time necessary for activation of the antioxidant system passes. These results may be a guide for determining the timing of treatment after I/R.

As an end product of lipid peroxidation, MDA is regarded as an indicator of oxidative stress. İlhan et al.²⁵ found that HBOT administered prior to ischaemia elicited a beneficial effect on renal I/R by reducing oxygen radical peroxidation of lipid membranes. In our study, the MDA levels of the groups that received HBOT (Groups 3 and 4) were higher than those of the other groups, although this did not reach to statistically significant level. The rise of the MDA levels may be considered to be a sign of oxidative damage thought to develop as a result of increased oxygen in a cellular level after HBOT. However, the elevation of antioxidant levels in the same groups may have mitigated peroxidative damage, providing a balance between the oxidant and antioxidant systems.

This study has several limitations. Firstly, the follow-up time is relatively short. However, the histology in the HBO

treated animals was little different compared to the surgical controls, so complications arising after longer follow-up seems unlikely. Secondly, the rats received HBOT based on only one dosing regimen. Other dosing regimens might yield more beneficial results, and whether the treatment used here was optimal for achieving maximum benefit from HBOT is unknown. Unfortunately, studies on the dose, duration, timing, and number of repetitions for HBOT are very limited in all its indications. Finally, observations gained from experimental animal models may not translate successfully to humans with similar clinical conditions.

The strengths of this study include being a very thoroughly planned and standardized experiment with blinded evaluation of eventual outcomes. Additionally, significant amelioration of tissue injury in our study group might add extra data to the literature on potential benefits of HBOT after I/R injury.

Conclusion

Tissue histology and oxidative stress parameters demonstrated a protective effect of HBOT against mesenteric I/R injury in this rat model, especially when initiated at 6 h after reperfusion. HBOT may ameliorate tissue injury as a supplementary intervention in mesenteric I/R scenarios.

References

- 1 Stoney RJ, Cunningham CG. Acute mesenteric ischemia. *Surgery*. 1993;114:489–90. PMID: 8367801.
- 2 Sise MJ. Mesenteric ischemia: the whole spectrum. *Scand J Surg*. 2010;99:106–10. doi: 10.1177/145749691009900212. PMID: 20679047.
- 3 Aliosmanoglu I, Gul M, Kapan M, Arikanoğlu Z, Taskesen F, Basol O, et al. Risk factors effecting mortality in acute mesenteric ischemia and mortality rates: a single center experience. *Int Surg*. 2013;98:76–81. doi: 10.9738/CC112.1. PMID: 23438281. PMCID: PMC3723155.
- 4 Mansour MA. Management of acute mesenteric ischemia. *Arch Surg*. 1999;134:328–30. doi:10.1001/archsurg.134.3.328. PMID: 10088579.
- 5 Kassahun WT, Schulz T, Richter O, Hauss J. Unchanged high mortality rates from acute occlusive intestinal ischemia: six

- year review. *Langenbecks Arch Surg*. 2008;393:163–71. doi: [10.1007/s00423-007-0263-5](https://doi.org/10.1007/s00423-007-0263-5). PMID: 18172675.
- 6 Weaver LK. Hyperbaric oxygen therapy indications, 13th ed. North Palm Beach (FL): Best Publishing Company; 2014.
 - 7 Tibbles PM, Edelsberg JS. Hyperbaric-oxygen therapy. *N Engl J Med*. 1996;334:1642–8. doi: [10.1056/NEJM199606203342506](https://doi.org/10.1056/NEJM199606203342506). PMID: 8628361.
 - 8 Gibson AJ, Davis FM. Hyperbaric oxygen therapy in the treatment of post cardiac surgical strokes - a case series and review of the literature. *Anaesth Intensive Care*. 2010;38:175–84. doi: [10.1177/0310057X1003800127](https://doi.org/10.1177/0310057X1003800127). PMID: 20191794.
 - 9 Matchett GA, Martin RD, Zhang JH. Hyperbaric oxygen therapy and cerebral ischemia: neuroprotective mechanisms. *Neurol Res*. 2009;31:114–21. doi: [10.1179/174313209X389857](https://doi.org/10.1179/174313209X389857). PMID: 19298750.
 - 10 Ellestad MH. Hyperbaric oxygen: its application in cardiology. A historical perspective and personal journey. *Cardiol Rev*. 2009;17:280–2. doi: [10.1097/CRD.0b013e3181bad02d](https://doi.org/10.1097/CRD.0b013e3181bad02d). PMID: 19829177.
 - 11 dos Santos L, Serra AJ, Antônio EL, Hull HF, Tucci PJ. Hyperbaric oxygenation applied immediately after coronary occlusion reduces myocardial necrosis and acute mortality in rats. *Clin Exp Pharmacol Physiol*. 2009;36:594–8. doi: [10.1111/j.1440-1681.2008.05118.x](https://doi.org/10.1111/j.1440-1681.2008.05118.x). PMID: 19673946.
 - 12 Verhaegh R, Petrat F, de Groot H. Attenuation of intestinal ischemic injury and shock by physostigmine. *J Surg Res*. 2015;194:405–14. doi: [10.1016/j.jss.2014.11.003](https://doi.org/10.1016/j.jss.2014.11.003). PMID: 25483738.
 - 13 Lowry OH, Rosebrough NJ, Farr AL, Randall RJ. Protein measurements with the Folin phenol reagent. *J Biol Chem*. 1951;193:265–75. PMID: 14907713.
 - 14 Aebi H. Catalase. *Methods of enzymatic analysis*. New York: Academic Press; 1974. p. 667–73.
 - 15 Ohkawa H, Ohishi N, Yagi K. Assay for lipid peroxides in animal tissues by thiobarbituric acid reaction. *Anal Biochem*. 1979;95:351–8. doi: [10.1016/0003-2697\(79\)90738-3](https://doi.org/10.1016/0003-2697(79)90738-3). PMID: 36810.
 - 16 Beutler E. Reduced glutathione (GSH). In: Bergmeyer HV, editor. *Red blood cell metabolism: A manual of biochemical methods*, 2nd ed. New York: Grune and Stratton; 1975. p. 112–4.
 - 17 Bertoletto PR, Chaves JC, Fagundes AT, Simões RS, Oshima CT, Simões Mde J, et al. Effect of different periods of hyperbaric oxygen on ischemia-reperfusion injury of rat small bowel. *Acta Cir Bras*. 2008;23:11–5. doi: [10.1590/S0102-86502008000100003](https://doi.org/10.1590/S0102-86502008000100003). PMID: 18278387.
 - 18 Thom SR. Hyperbaric oxygen: its mechanisms and efficacy. *Plast Reconstr Surg*. 2011;127 Suppl 1:131S–141S. doi: [10.1097/PRS.0b013e3181fbc2bf](https://doi.org/10.1097/PRS.0b013e3181fbc2bf). PMID: 21200283. PMCID: PMC3058327.
 - 19 Shute K. Effect of intraluminal oxygen on experimental ischaemia of the intestine. *Gut*. 1976;17:1001–6. doi: [10.1136/gut.17.12.1001](https://doi.org/10.1136/gut.17.12.1001). PMID: 1017710. PMCID: PMC1411228.
 - 20 Ramalho RJ, de Oliveira PS, Cavaglieri RC, Silva C, Medeiros PR, Filho DM, et al. Hyperbaric oxygen therapy induces kidney protection in an ischemia/reperfusion model in rats. *Transplant Proc*. 2012;44:2333–6. doi: [10.1016/j.transproceed.2012.07.020](https://doi.org/10.1016/j.transproceed.2012.07.020). PMID: 23026586.
 - 21 Gaydar V, Ezrachi D, Dratviman-Storobinsky O, Hofstetter S, Avraham-Lubin BC, Goldenberg-Cohen N. Reduction of apoptosis in ischemic retinas of two mouse models using hyperbaric oxygen treatment. *Invest Ophthalmol Vis Sci*. 2011;52:7514–22. doi: [10.1167/iov.11-7574](https://doi.org/10.1167/iov.11-7574). PMID: 21873680.
 - 22 Rubinstein I, Abassi Z, Milman F, Ovcharenko E, Coleman R, Winaver J, et al. Hyperbaric oxygen treatment improves GFR in rats with ischaemia/reperfusion renal injury: a possible role for the antioxidant/oxidant balance in the ischaemic kidney. *Nephrol Dial Transplant*. 2009;24:428–36. doi: [10.1093/ndt/gfn511](https://doi.org/10.1093/ndt/gfn511). PMID: 18799609. PMCID: PMC2639336.
 - 23 Emir S, Gurdal SO, Sozen S, Bali I, Yesildag E, Celik A, et al. Does hyperbaric oxygen therapy reduce the effects of ischemia on colonic anastomosis in laparoscopic colon resection? *Ann Ital Chir*. 2016;87:83–91. PMID: 27026260.
 - 24 Pateria P, Chong A. A recurrent, ischaemic ileocolonic anastomosis ulcer refractory to surgery treated with hyperbaric oxygen. *Diving Hyperb Med*. 2018;48:194–6. doi: [10.28920/dhm48.3.194-196](https://doi.org/10.28920/dhm48.3.194-196). PMID: 30199892. PMCID: PMC6205864.
 - 25 Ilhan H, Eroglu M, Inal V, Eyi YE, Arziman I, Yildirim AO, et al. Hyperbaric oxygen therapy alleviates oxidative stress and tissue injury in renal ischemia/reperfusion injury in rats. *Ren Fail*. 2012;34:1305–8. doi: [10.3109/0886022X.2012.723776](https://doi.org/10.3109/0886022X.2012.723776). PMID: 23009323.

Conflicts of interest and funding: nil

Submitted: 06 April 2019

Accepted after revision: 25 July 2019

Copyright: This article is the copyright of the authors who grant *Diving and Hyperbaric Medicine* a non-exclusive licence to publish the article in electronic and other forms.